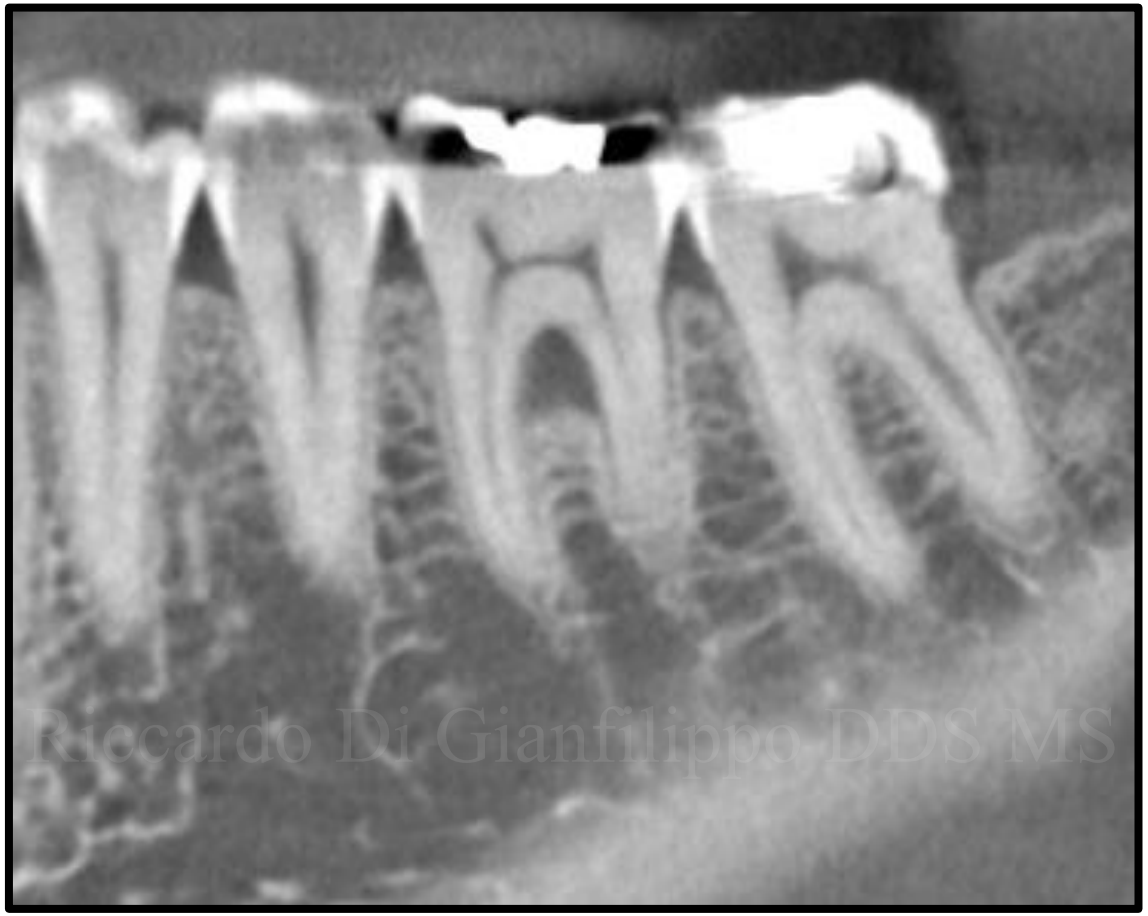
Comparison

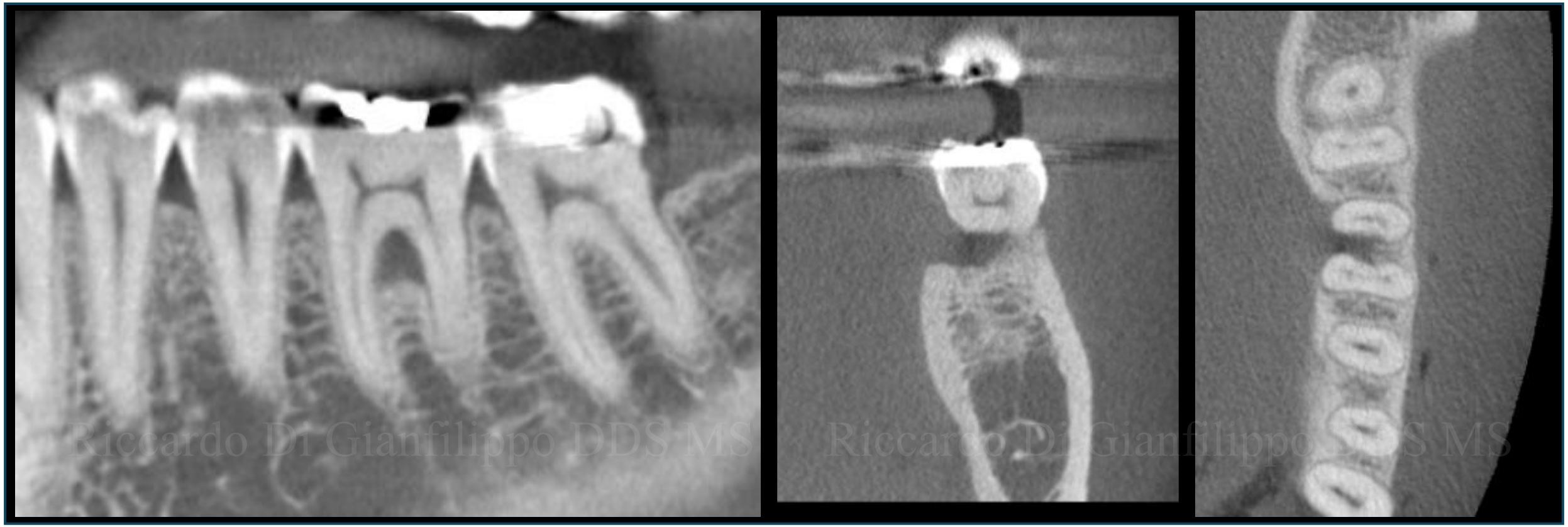
Baseline



6 months after GTR



Radiographic examination: CBCT



Clinical view





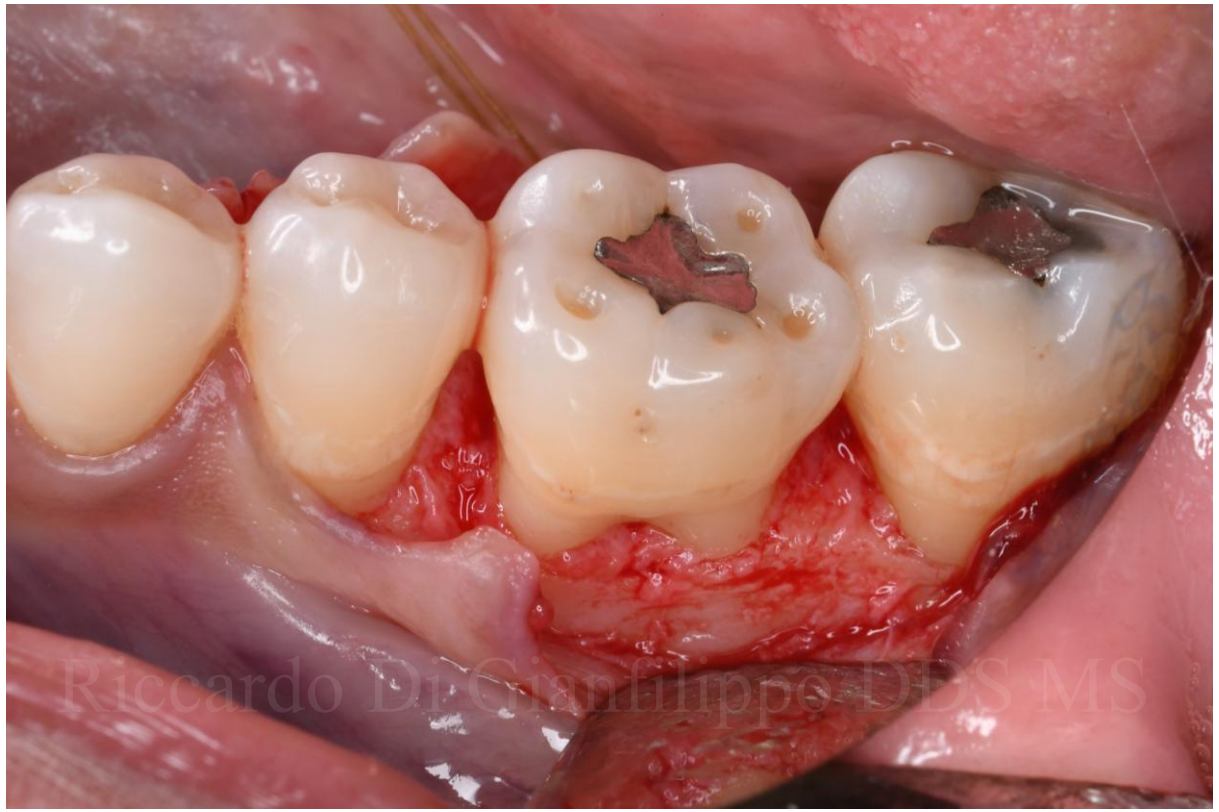
Periochart


3
3
3
Riccardo Di Gianfilippo DDS MS


3
3
7
Riccardo Di Gianfilippo DDS MS

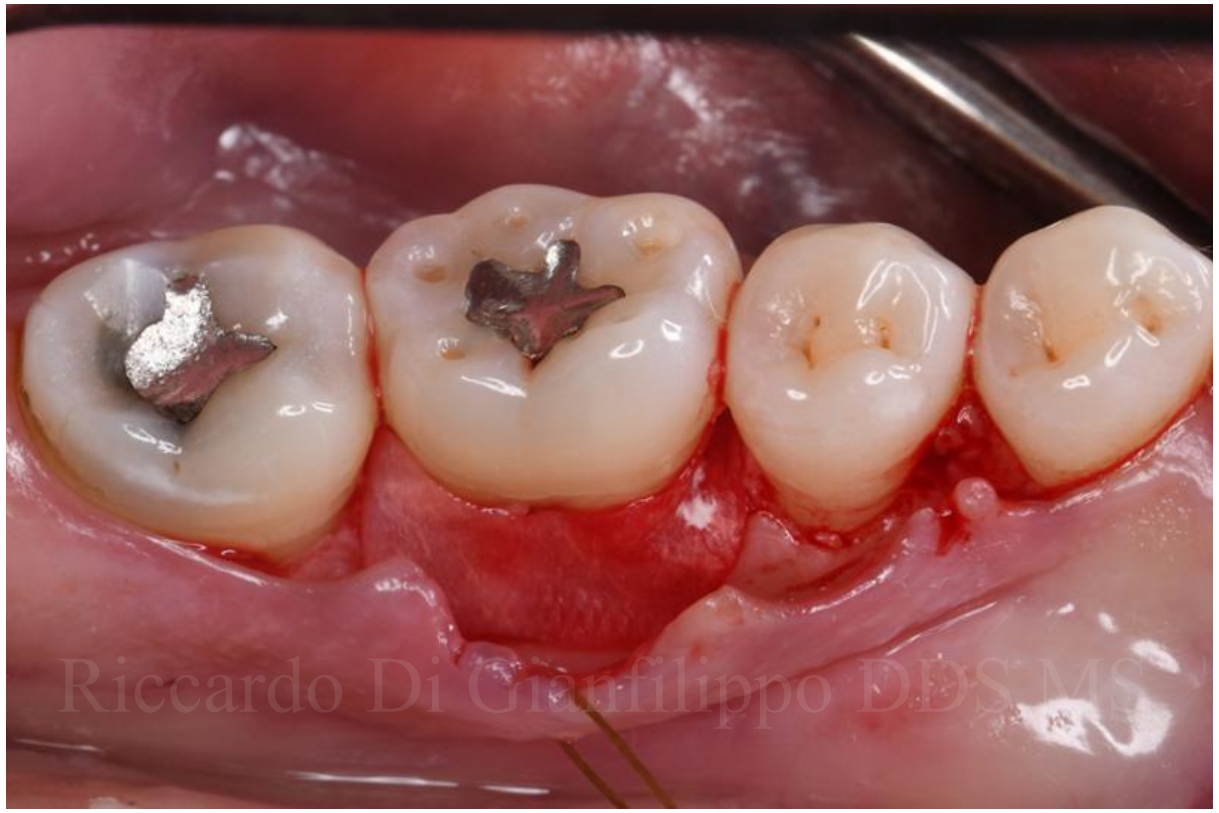
Degranulation and debridement





Guided tissue regeneration with SDBA (Puross) and collagen membrane (Renovix)





Suturing


Riccardo Di Gianfilippo DDS MS


Riccardo Di Gianfilippo DDS MS

Follow-up 2 months





Re-evaluation: 6 months



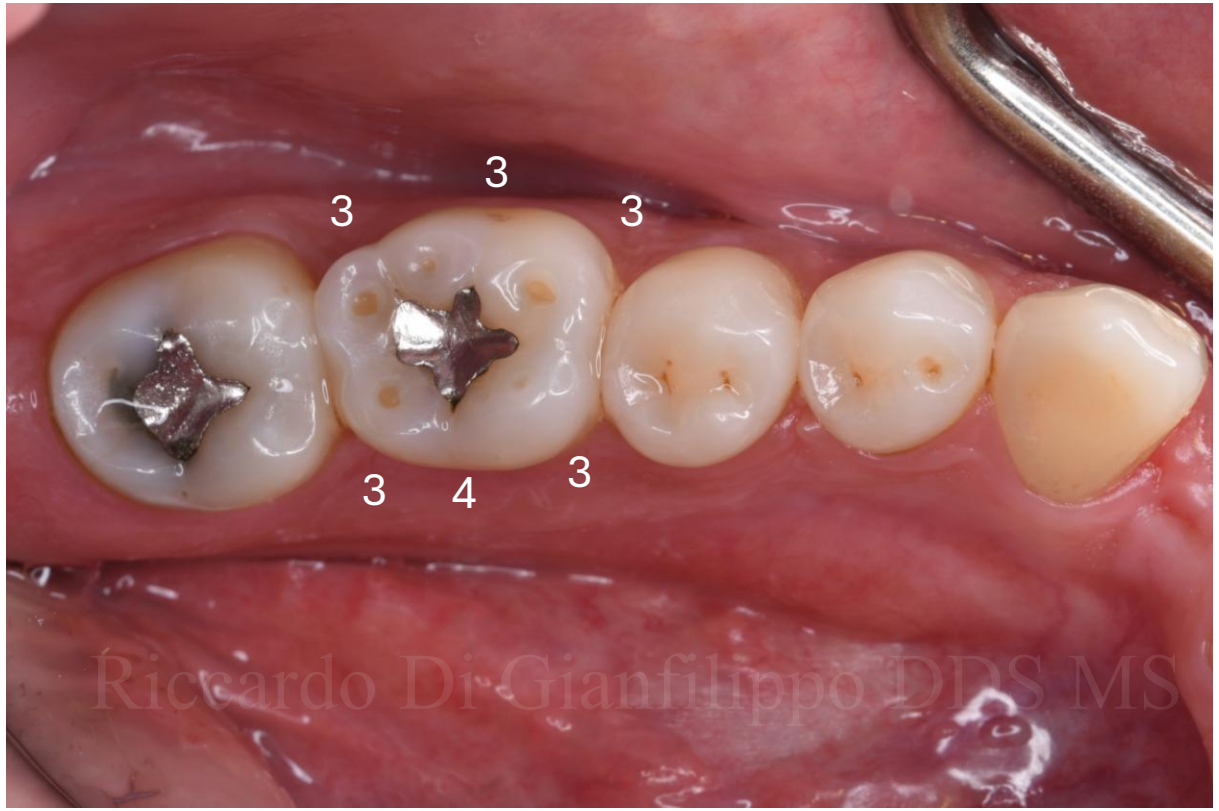


Re-evaluation: 6 months





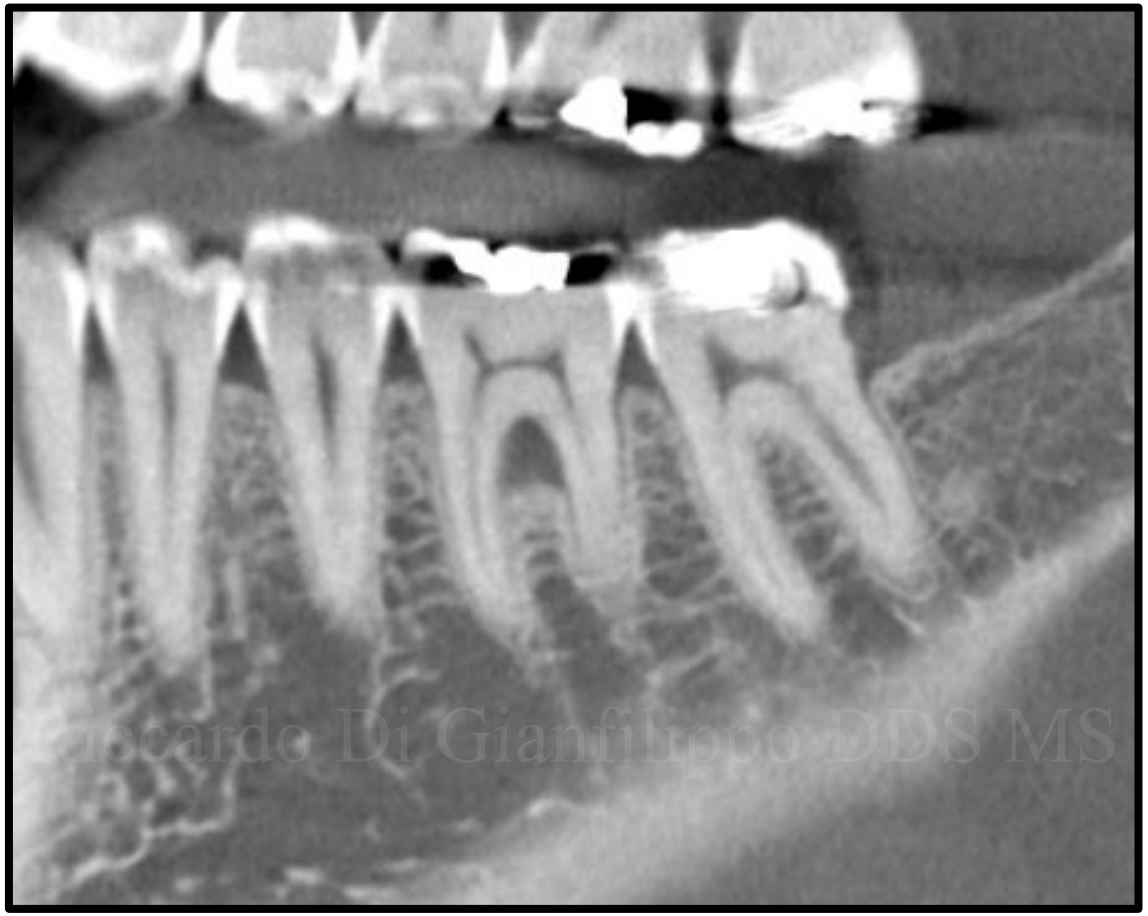
Re-evaluation: 6 months





Re-evaluation: 6 months

Baseline



6 months after GTR



Riccardo Di Gianfilippo DDS MS

Re-evaluation: 9 months





Re-evaluation: 9 months

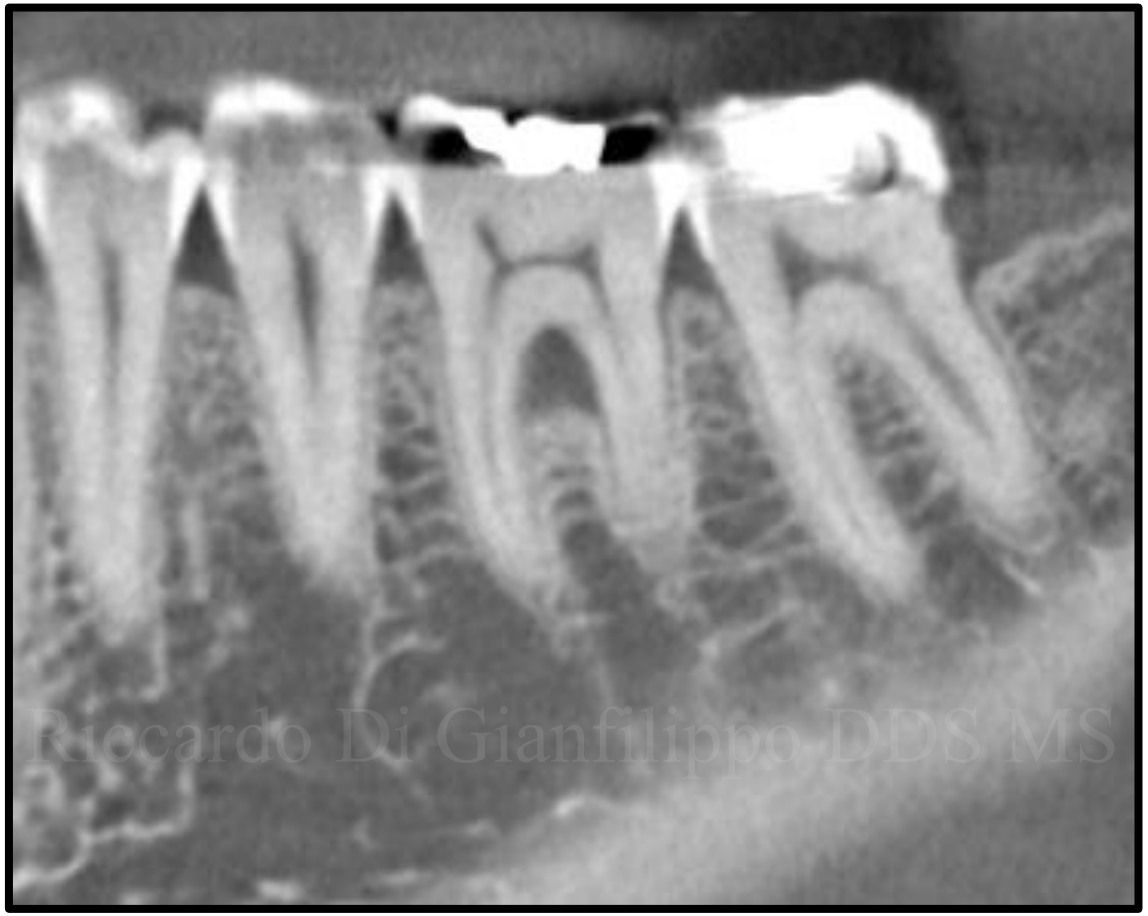


6 months: Remineralization in progress



Comparison

Baseline



6 months after GTR

