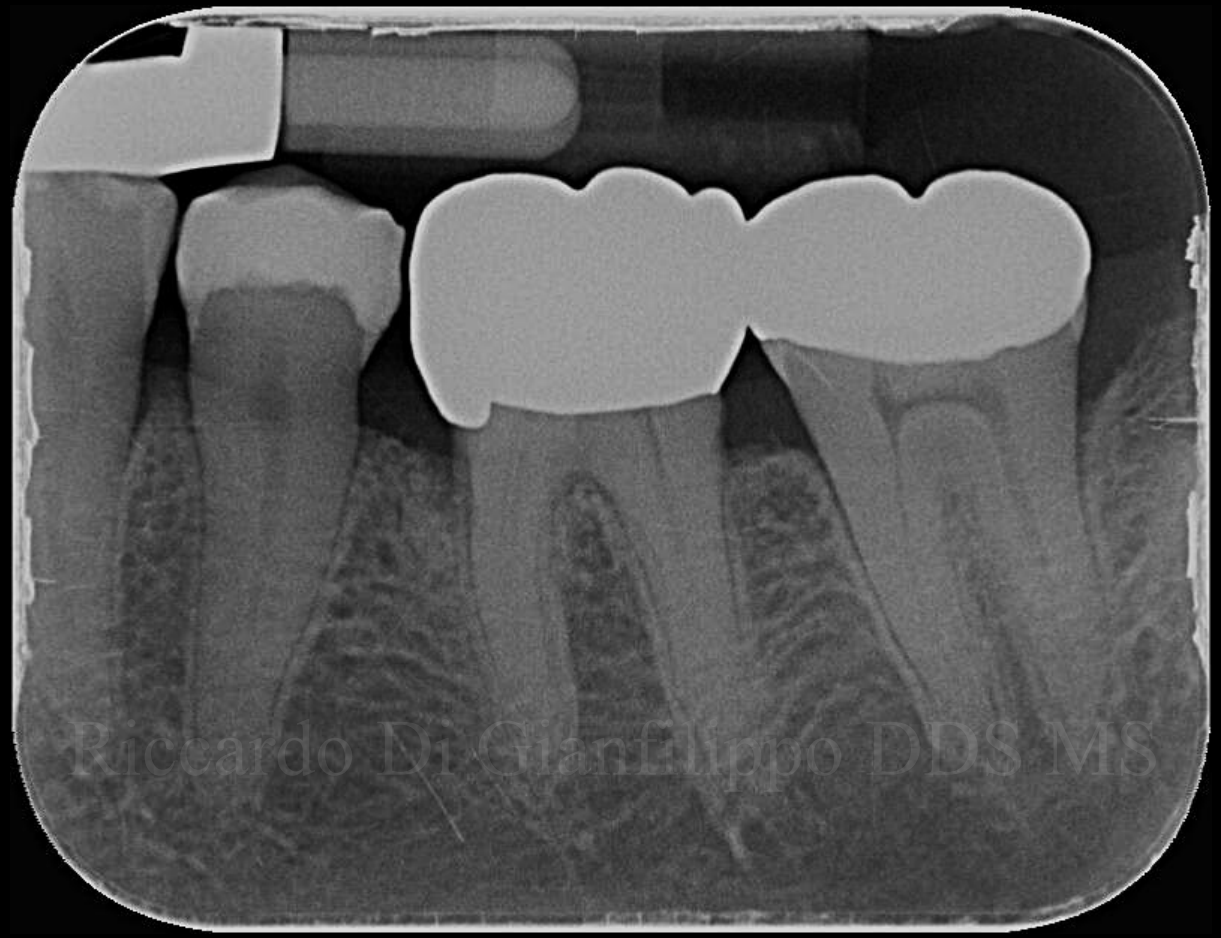
Comparison

Baseline



2 years



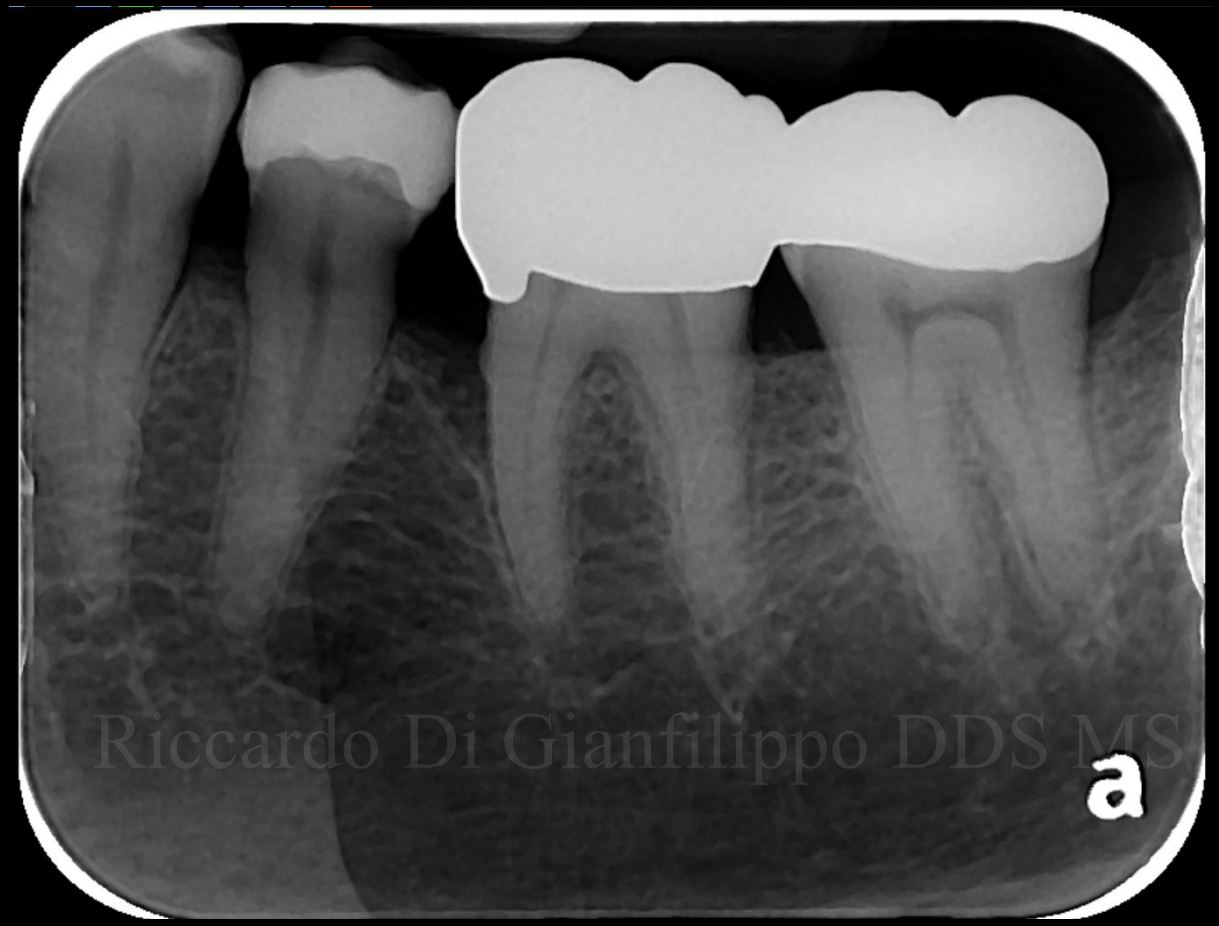
Riccardo Di Gianfilippo DDS MS
Riccardo Di Gianfilippo DDS MS

Clinical examination





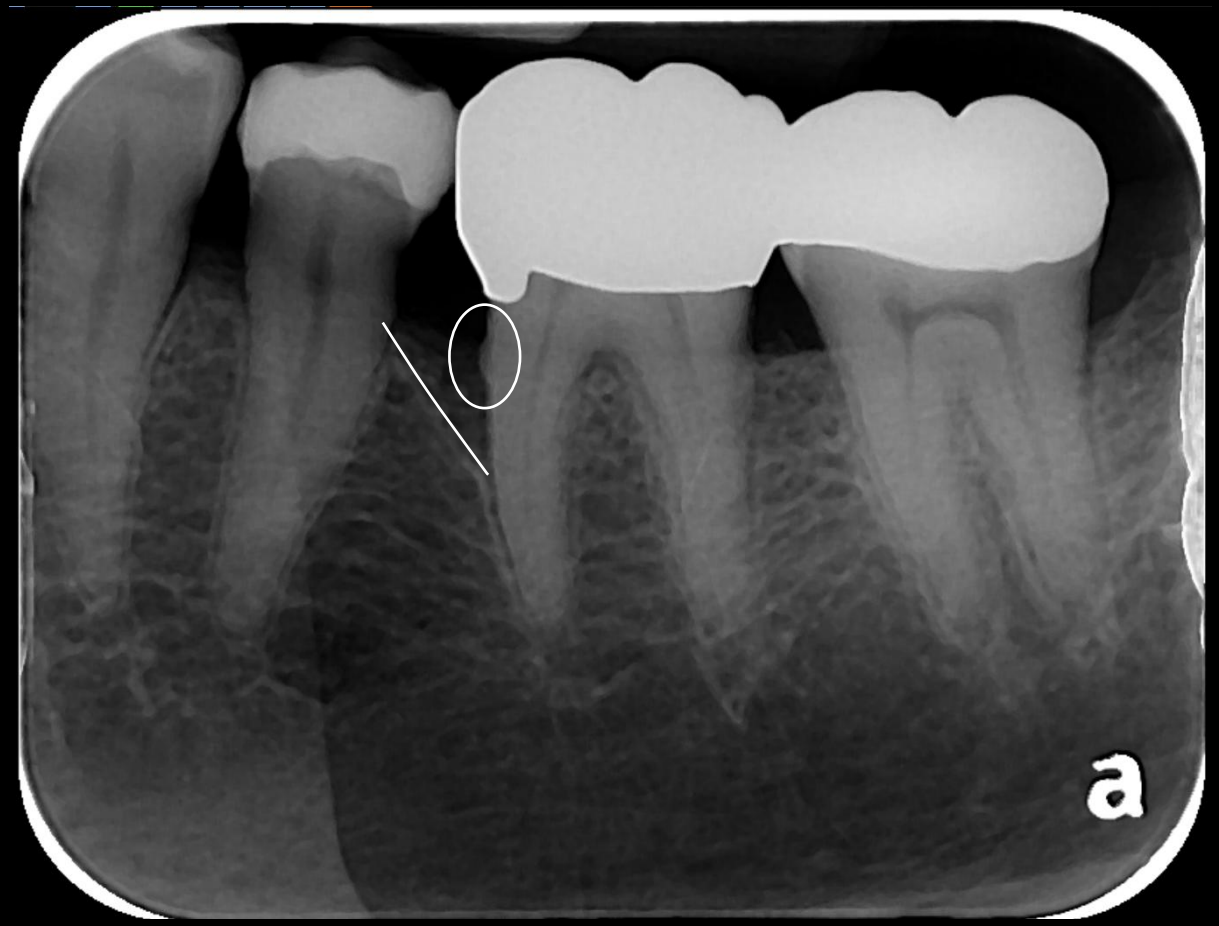
Radiographic examination





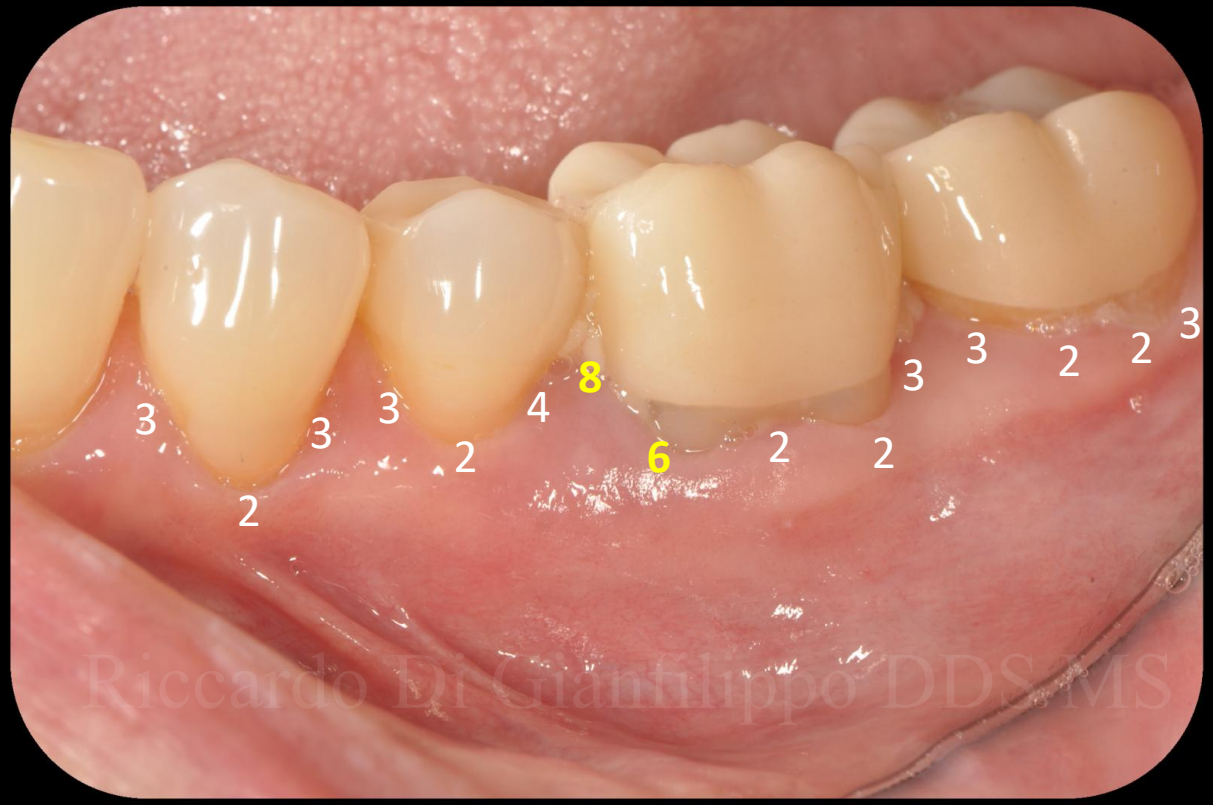
Riccardo Di Gianfilippo DDS MS
Riccardo Di Gianfilippo DDS MS

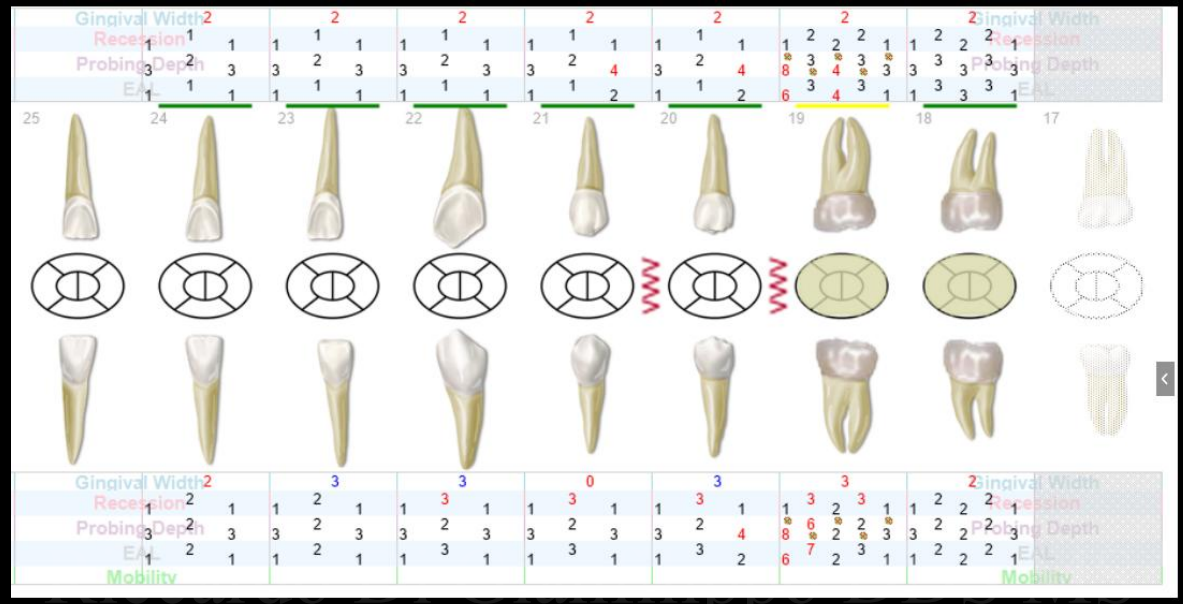
Radiographic examination



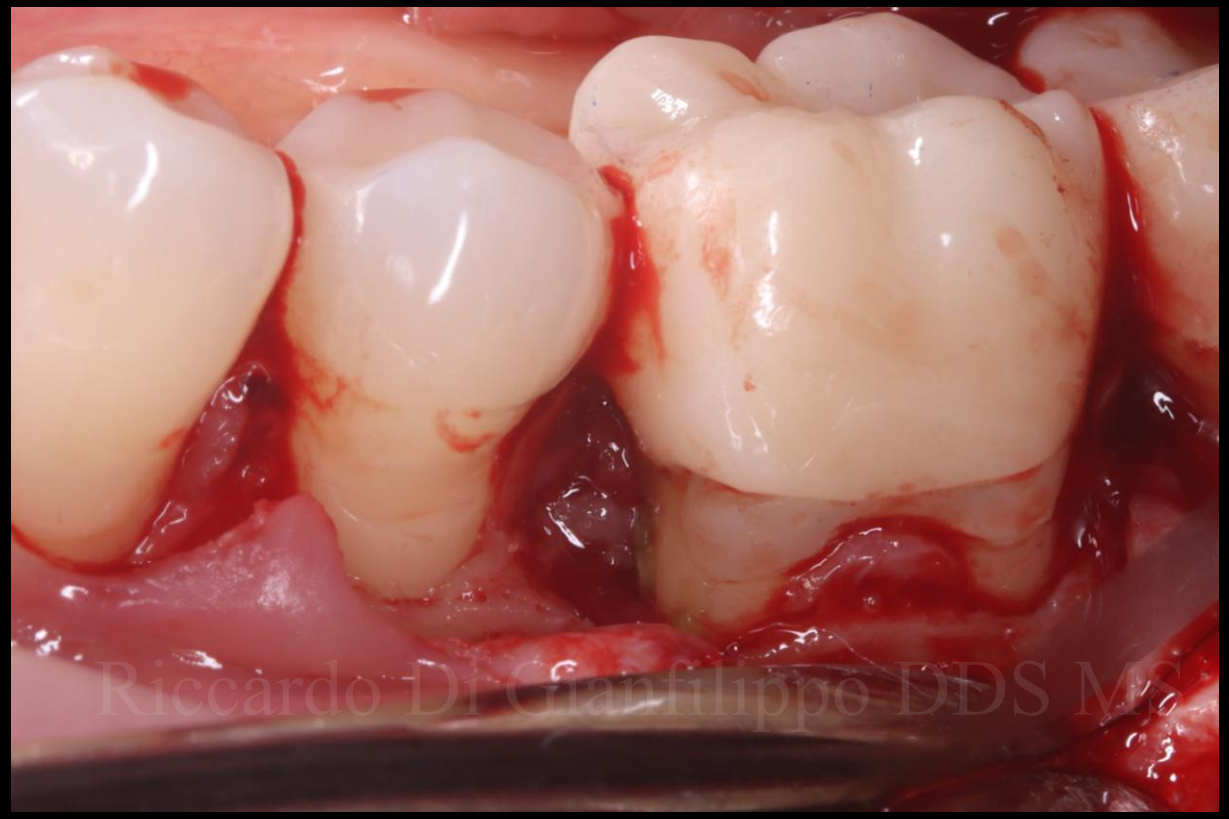


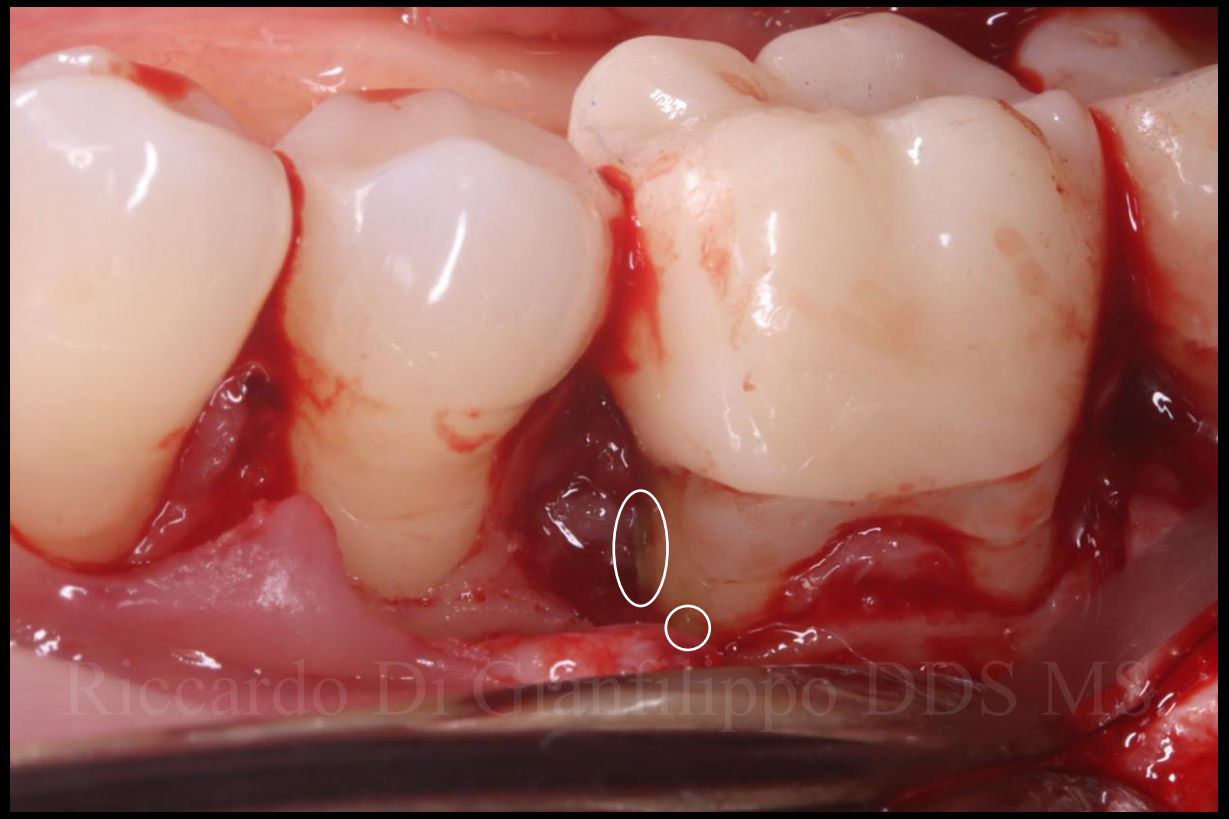
Periodontal chart





Subgingival calculus





Degranulation and debridement





Guided tissue regeneration

BioOss bovine bone mineral



BioGuide collagen membrane



Suturing

Caprosyn 6-0





Follow-up: 4 months





Comparison

Baseline

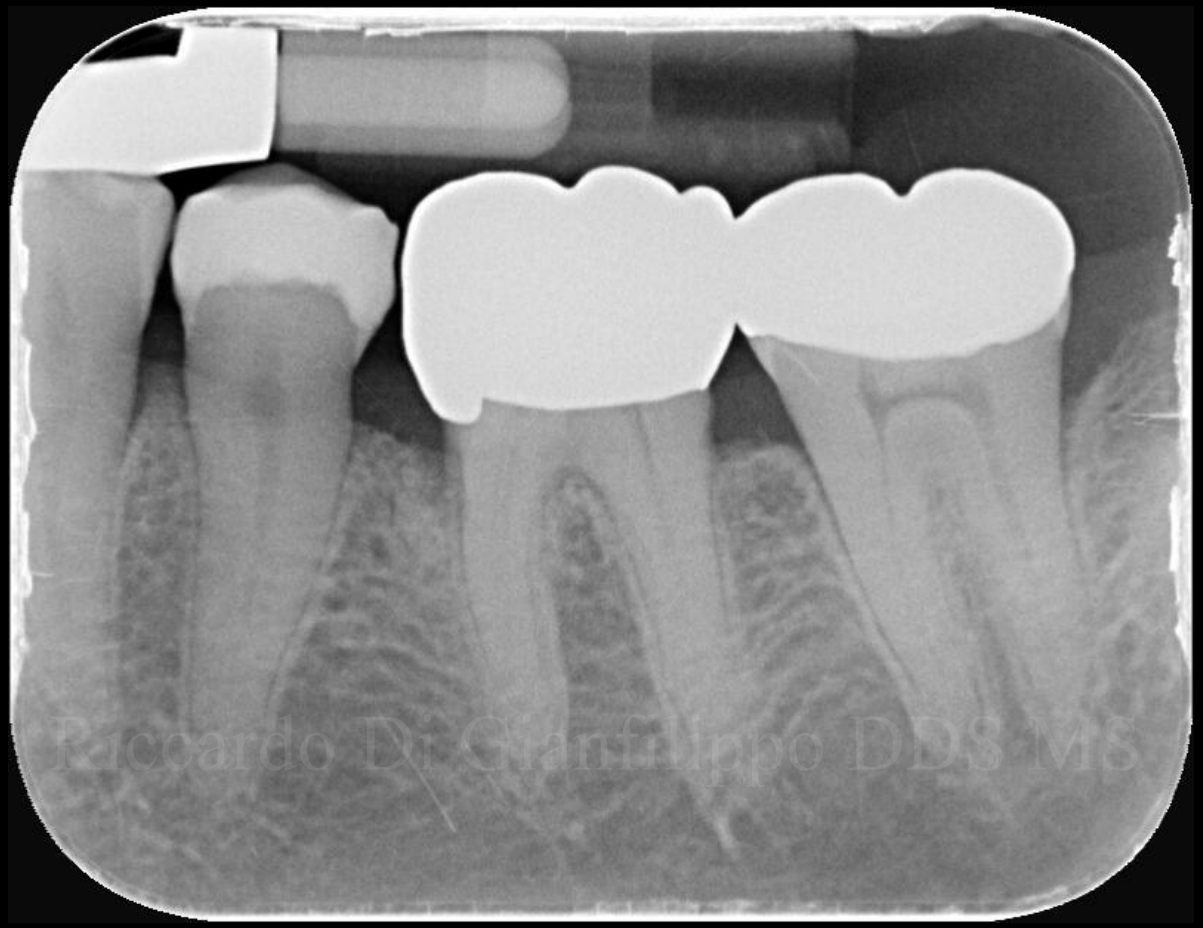


4 months



Follow-up: 2 years





October 2023



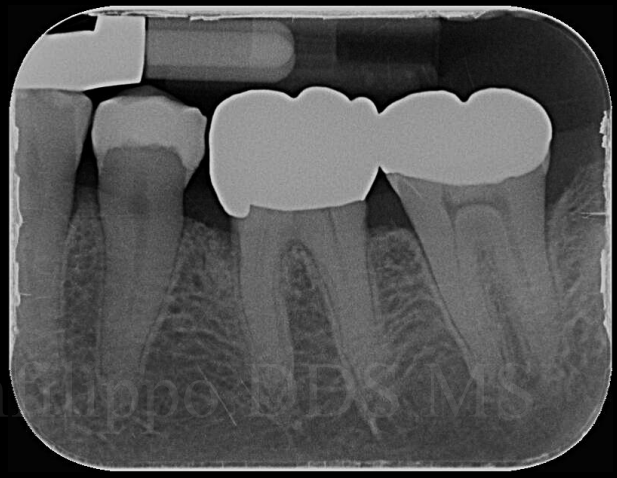
October 2023



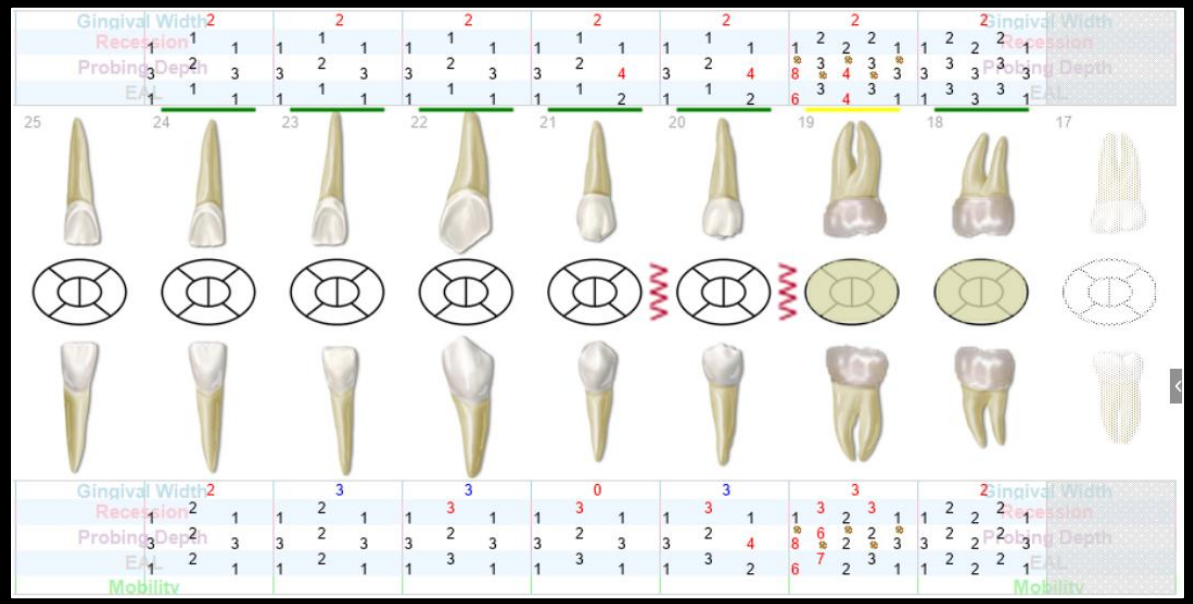
February 2024

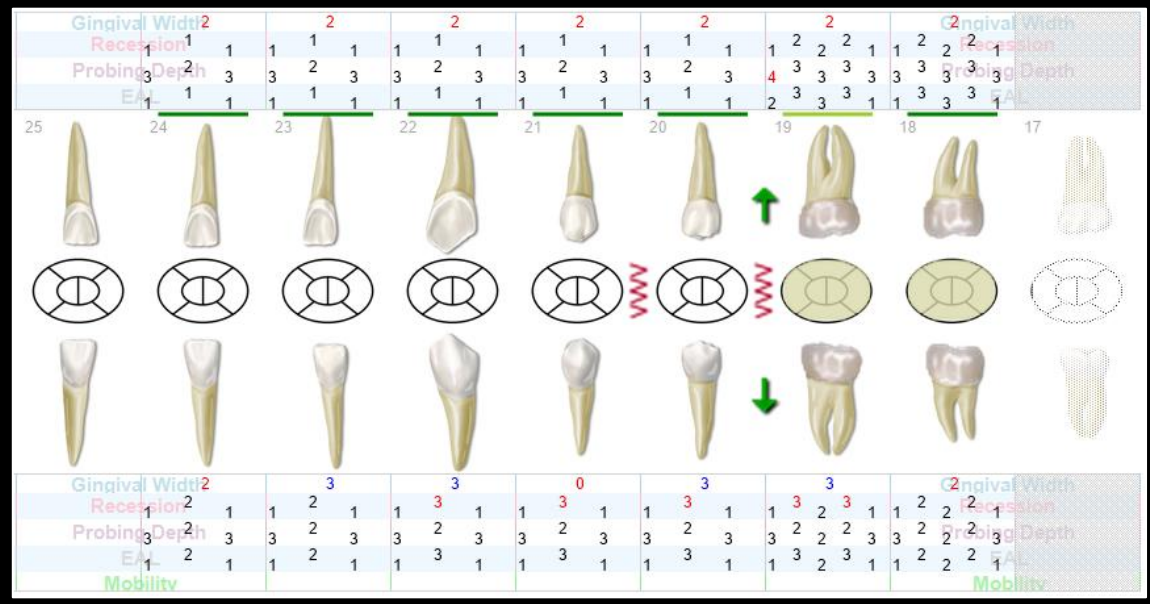


February 2026



Riccardo Di Gianfilippo DDS MS



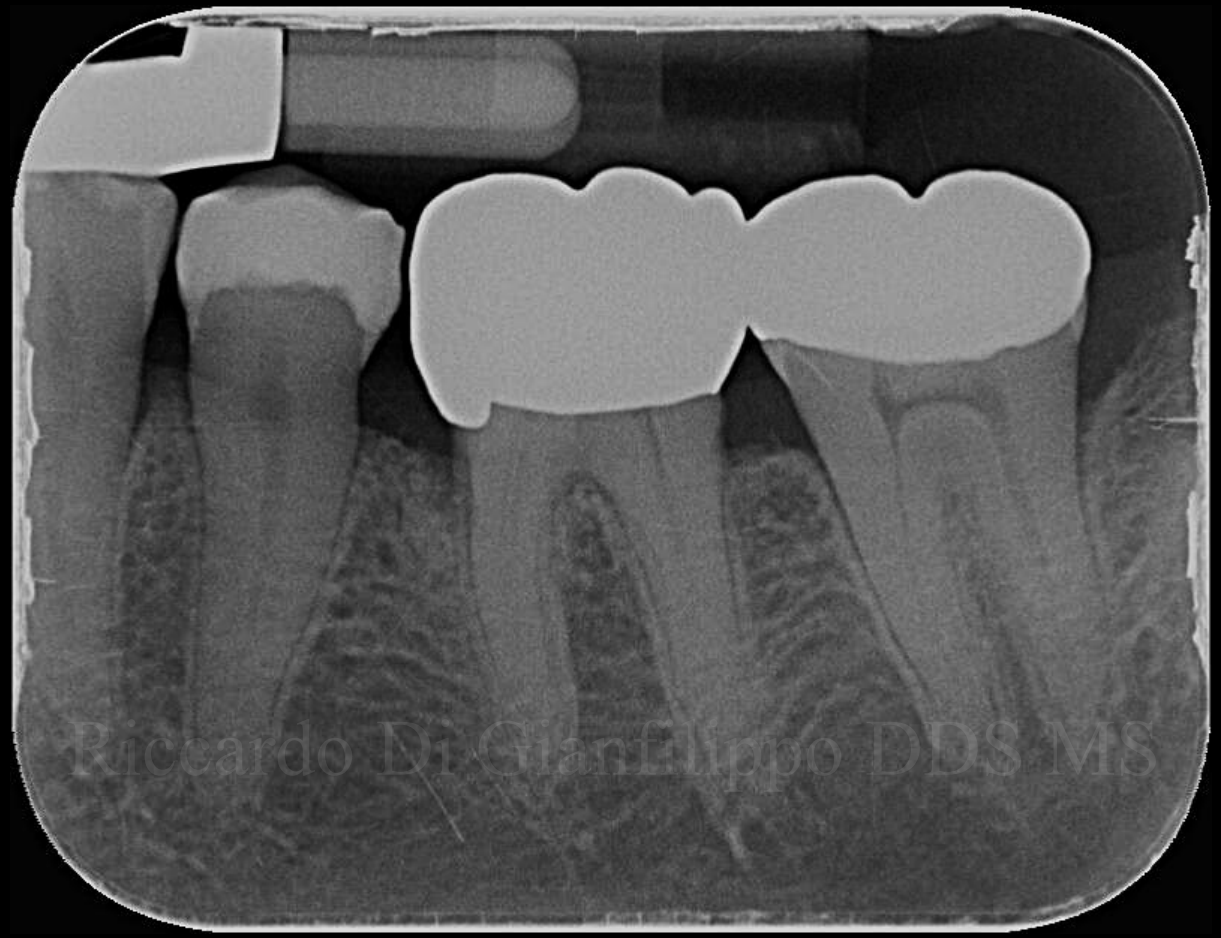


Comparison

Baseline



2 years



Riccardo Di Gianfilippo DDS MS
Riccardo Di Gianfilippo DDS MS