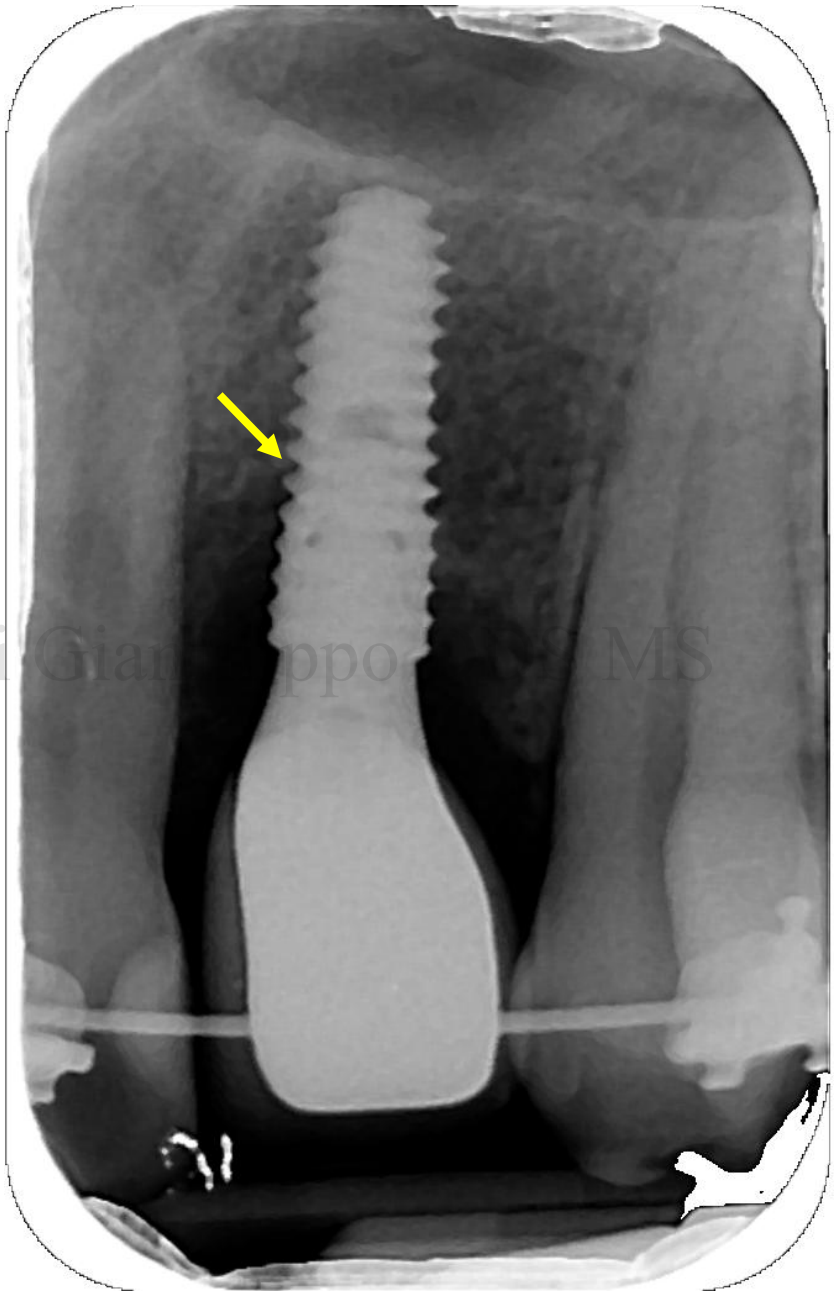
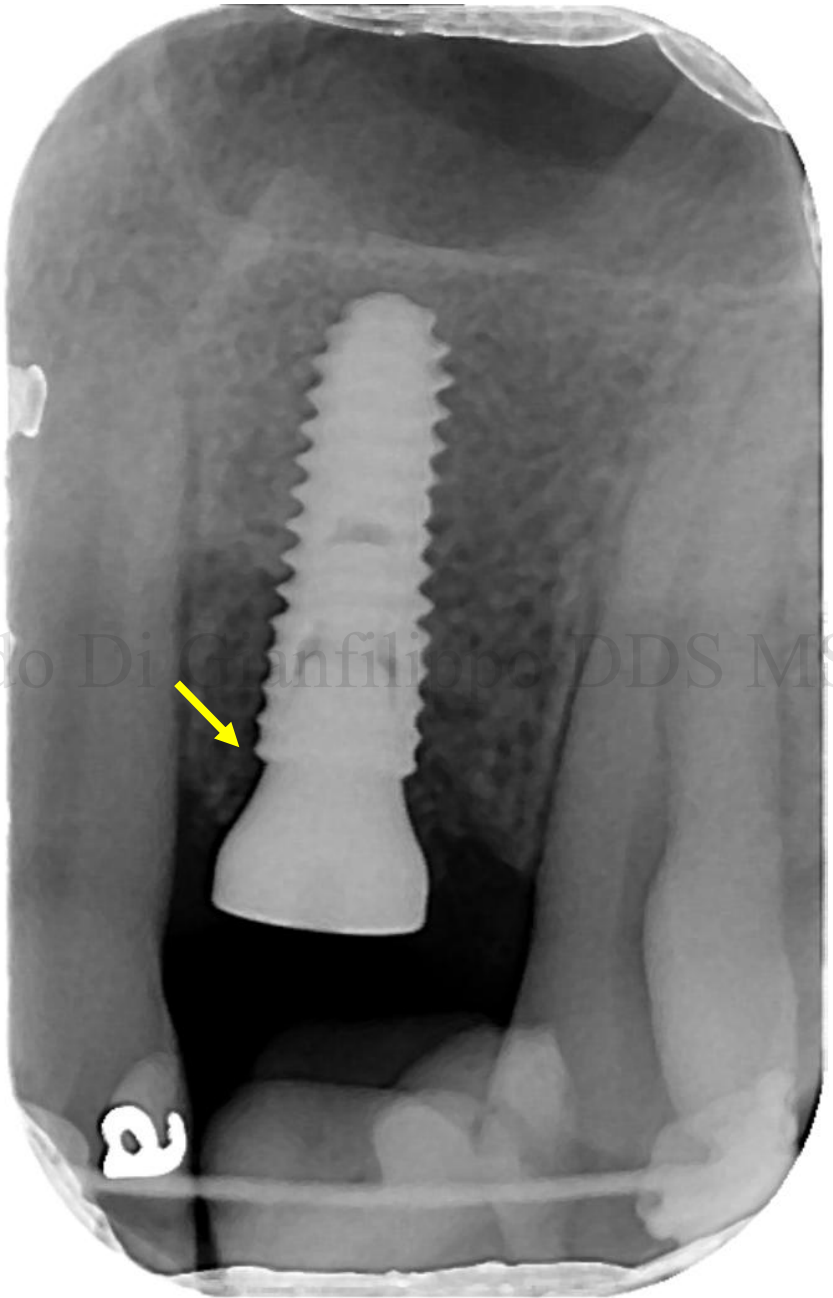
Comparison

Baseline



3 months

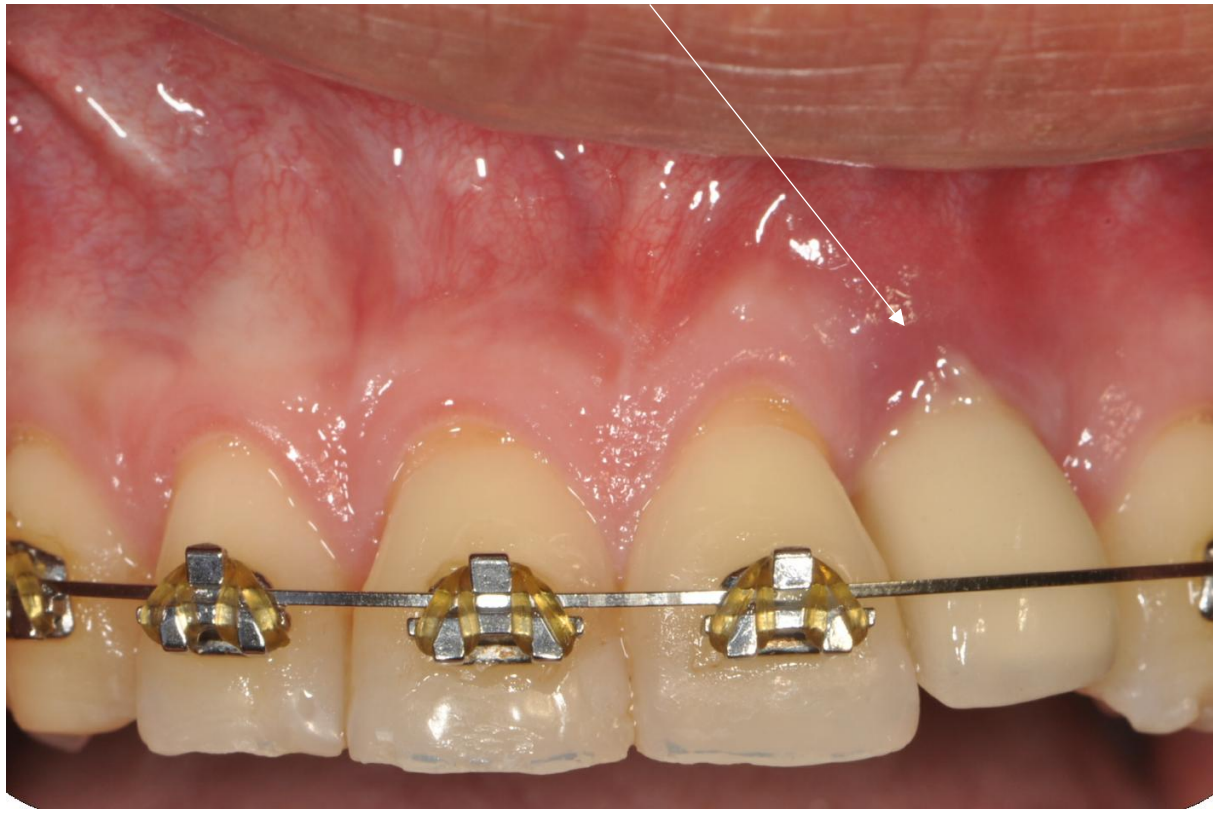


Riccardo Di Gianfilippo DDS MS Riccardo Di Gianfilippo DDS MS

Clinical examination



Active suppuration



Radiographic examination

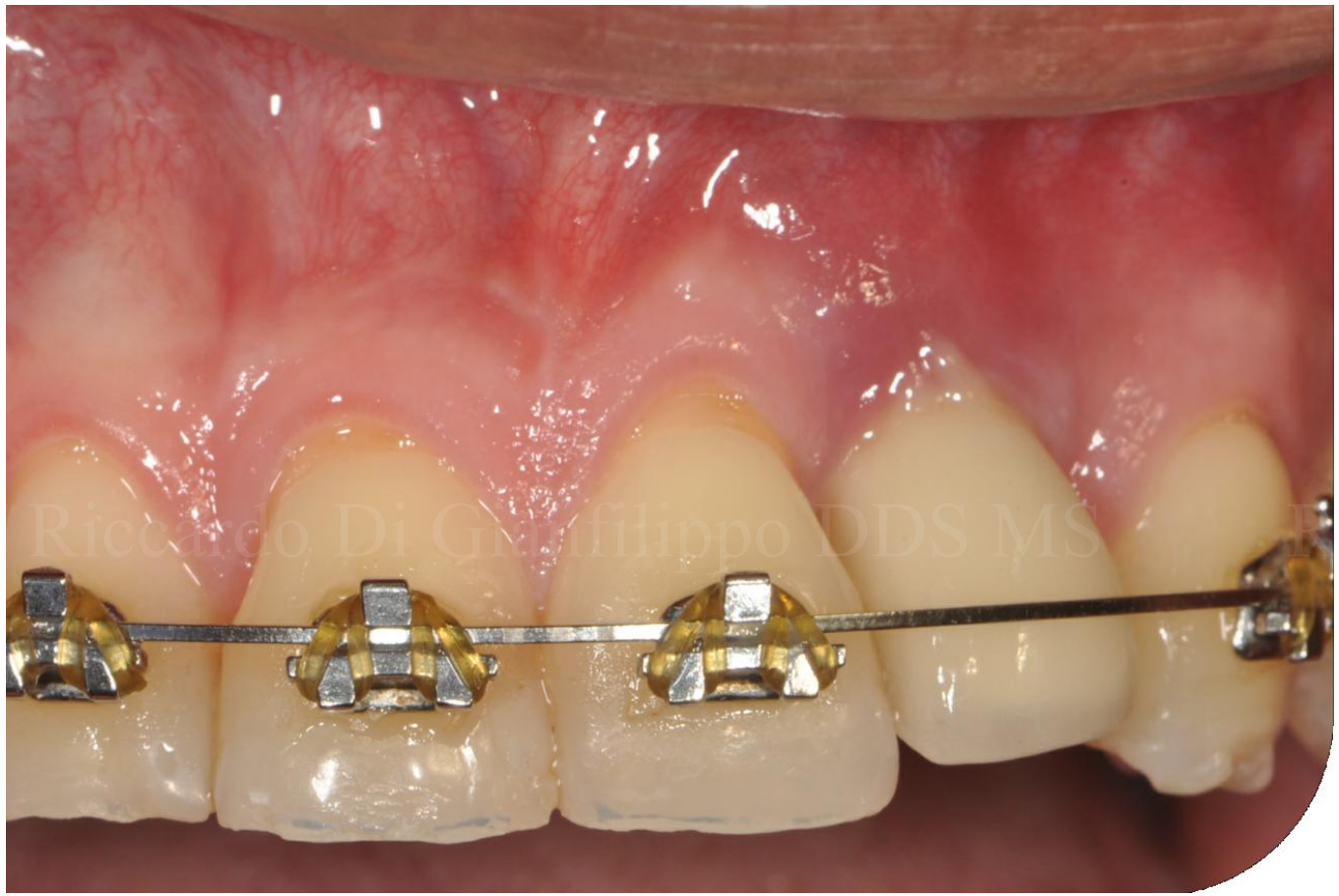








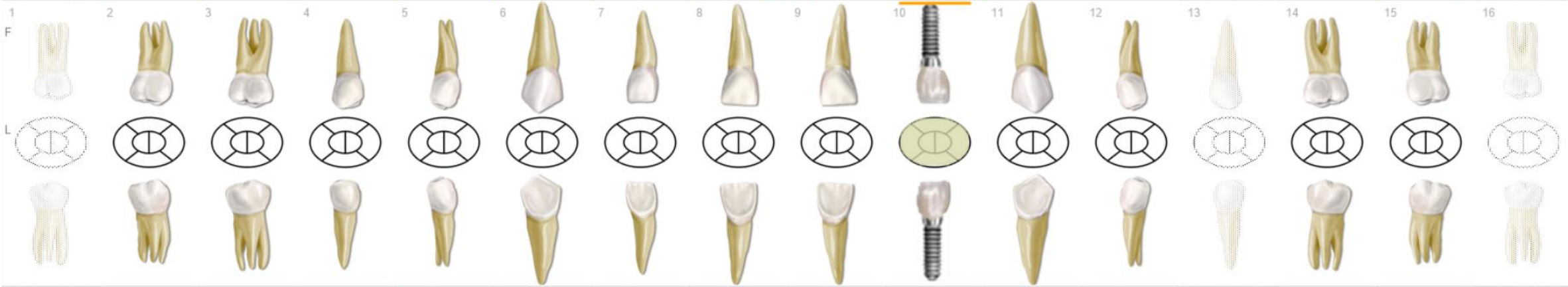
Riccardo Di Gi filippo DDS MS Riccardo Di Gi filippo DDS MS



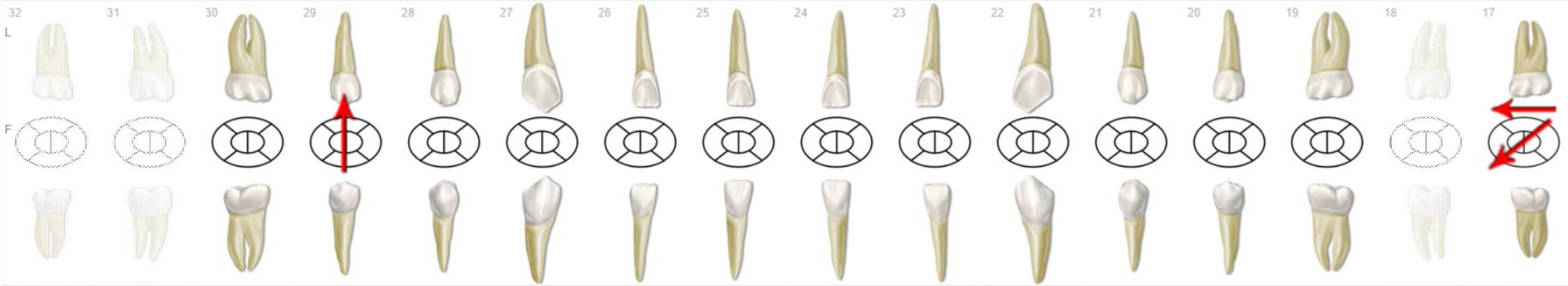


Riccardo Di Gianfilippo DDS MS

Gingival Width			0	0	0	1	Gingival Width 1	0	1	1						Gingival Width
Recession			3				Recession									Recession
Probing Depth			1 3 0 3 2 4	0 3 0 3 2 4	0 3 0 3 2 4	0 3 0 3 2 4	Probing Depth 2 3 1 3 2 4	1 1 1 9 4 6	1 2 1 4 2 3	1 3 2 3 2 4						Probing Depth
EAL			3				EAL	3								EAL
Mobility			1 1	0 2 0	0 2 0	0 2 0	Mobility 0 2 2	7 4	2 2 1	1 3 3						Mobility



Recession			0	0	0	0	Recession 1	1	1	1						Recession
Probing Depth			0 3 0 3 1 3	0 3 0 3 1 3	0 3 0 3 1 3	0 3 0 3 1 3	Probing Depth 3 3 1 3 2 3	1 1 1 7 4 3	1 1 2 3 3 3	0 1 2 3 2 3						Probing Depth
EAL			0	0	0	0	EAL 0 2 1	5 3 1	0 2 0	0 2 2						EAL
Gingival Width							Gingival Width									Gingival Width
Recession							Recession									Recession
Probing Depth							Probing Depth									Probing Depth
EAL							EAL									EAL



Gingival Width							Gingival Width									Gingival Width
Recession							Recession									Recession
Probing Depth							Probing Depth									Probing Depth
EAL							EAL									EAL
Mobility							Mobility									Mobility

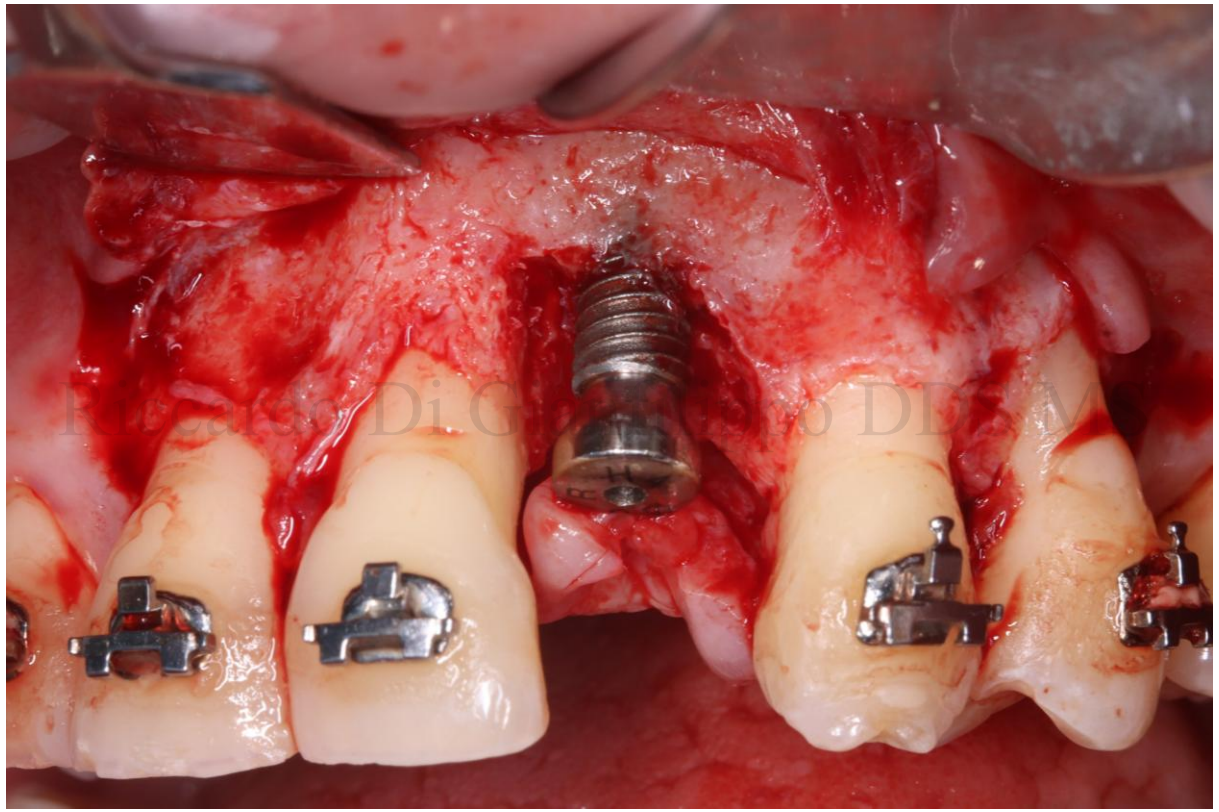
Clinical examination

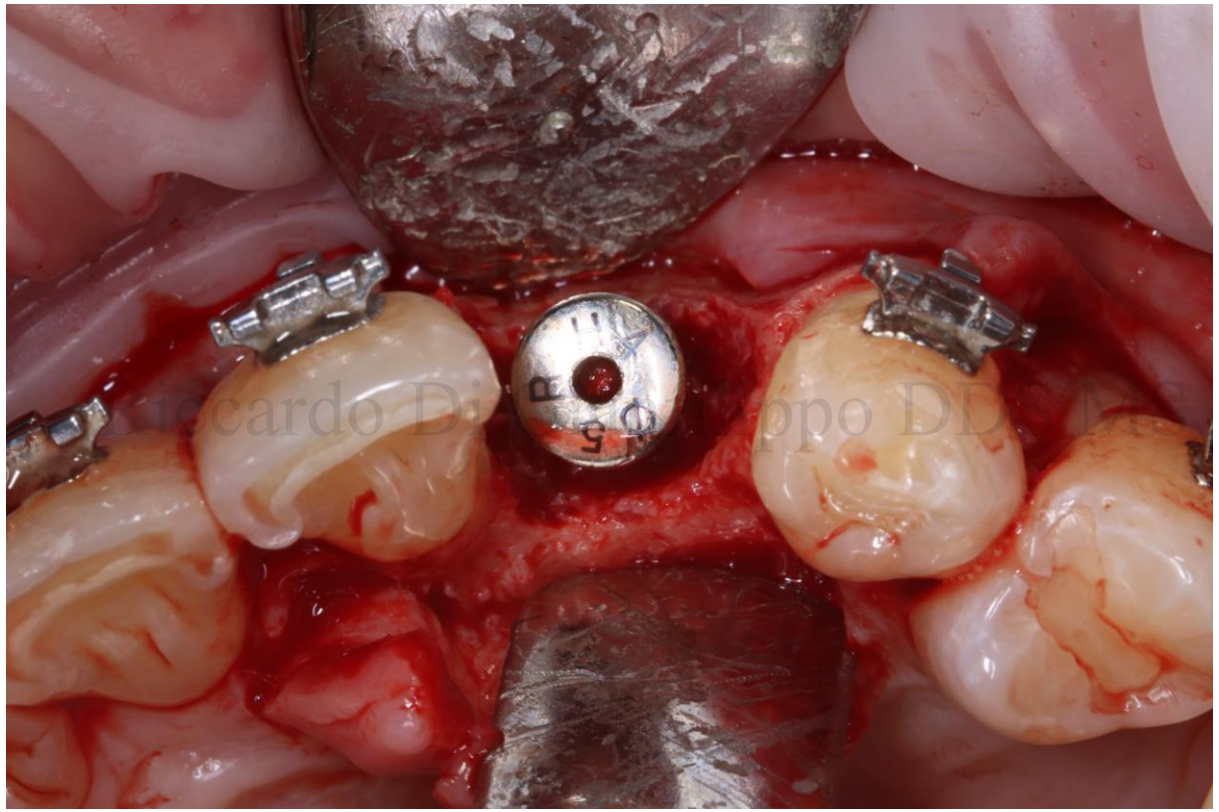

Riccardo Di Giampippo DDS MS


Riccardo Di Giampippo DDS MS

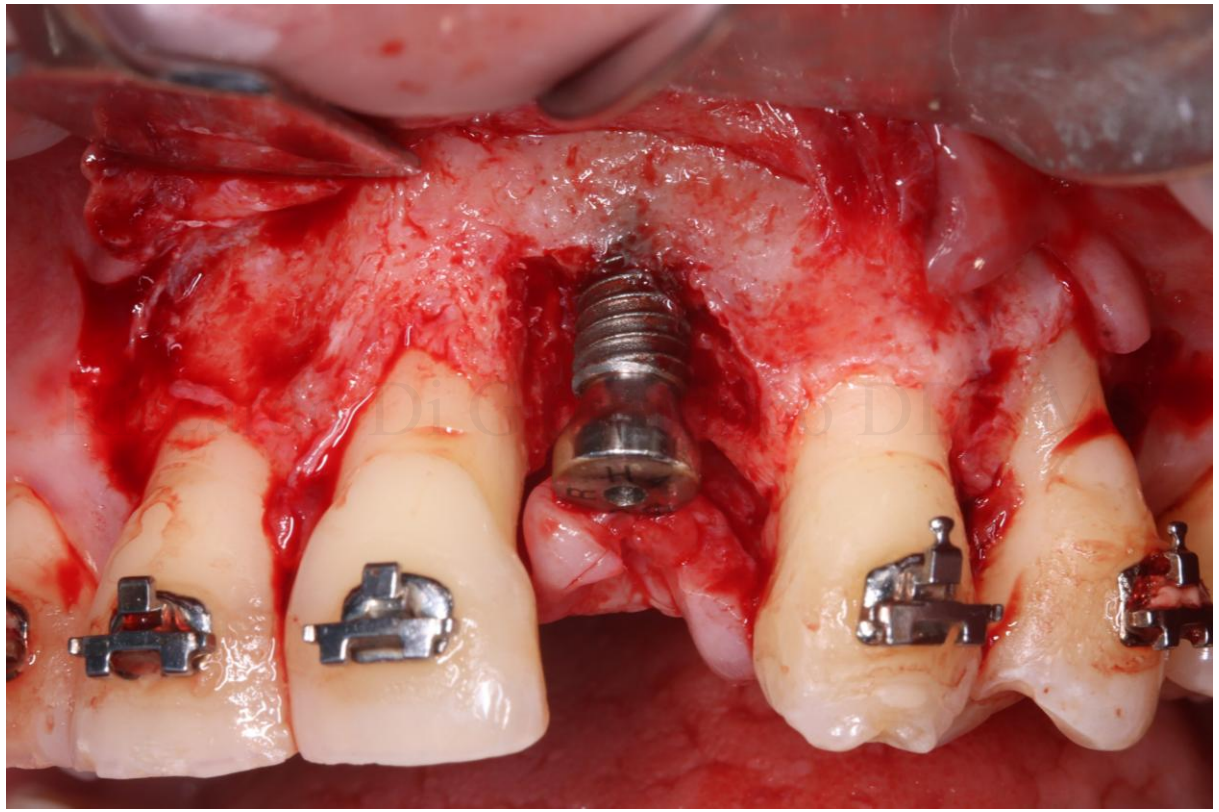
Peri-implant debridement

Ti-brushes, hand instruments, irrigation with CHX and saline solution

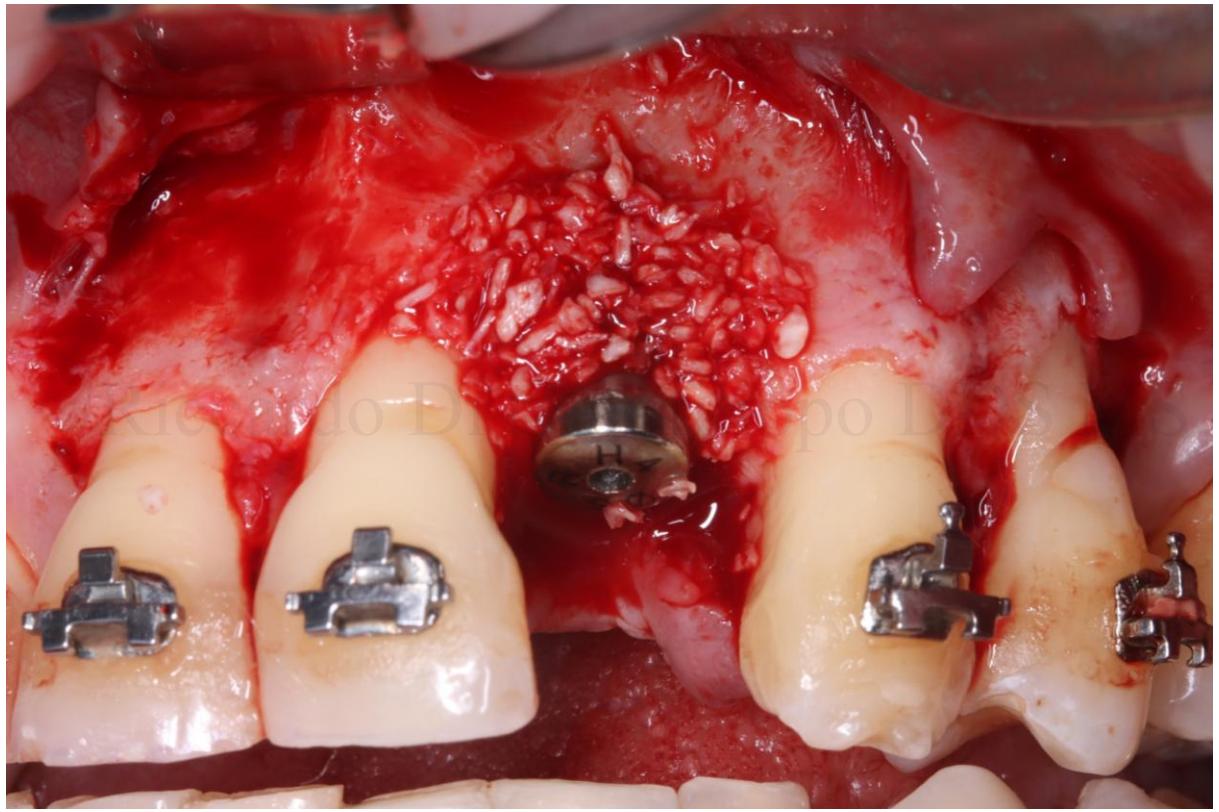




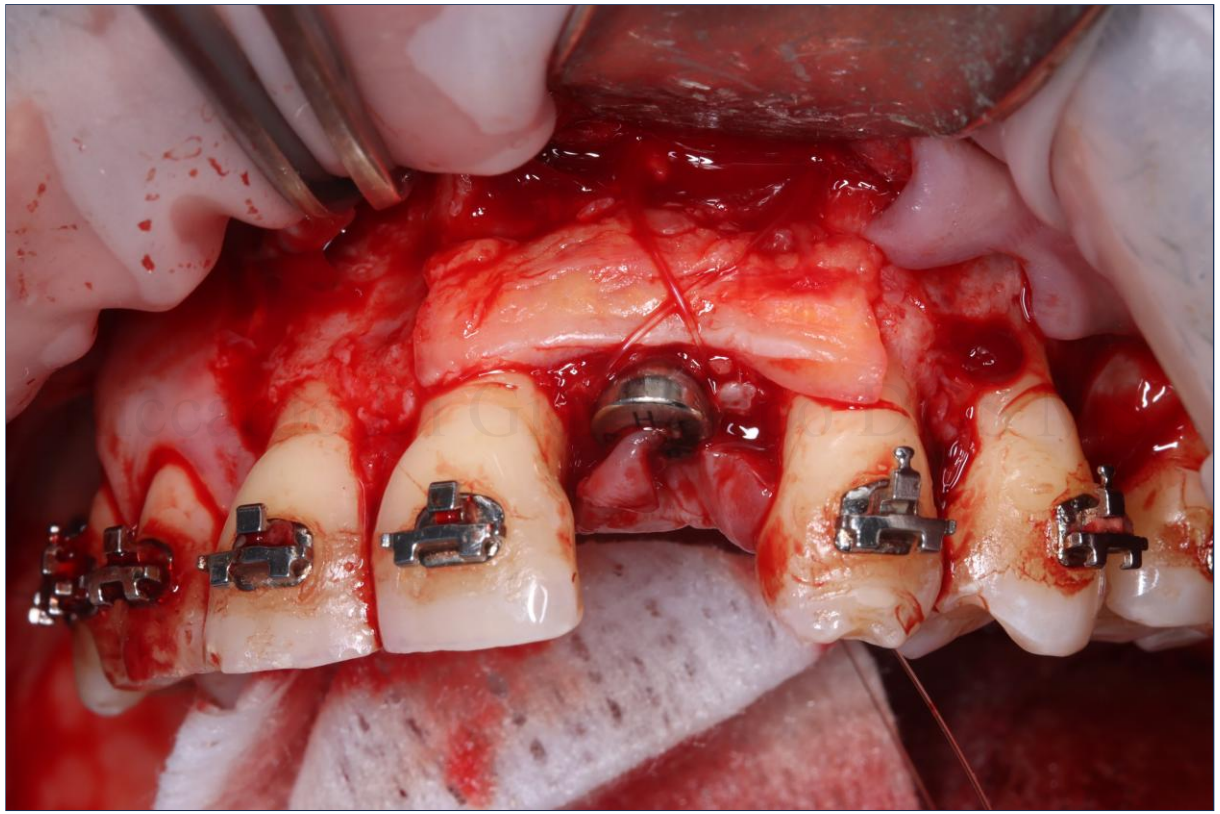
Reconstructive therapy

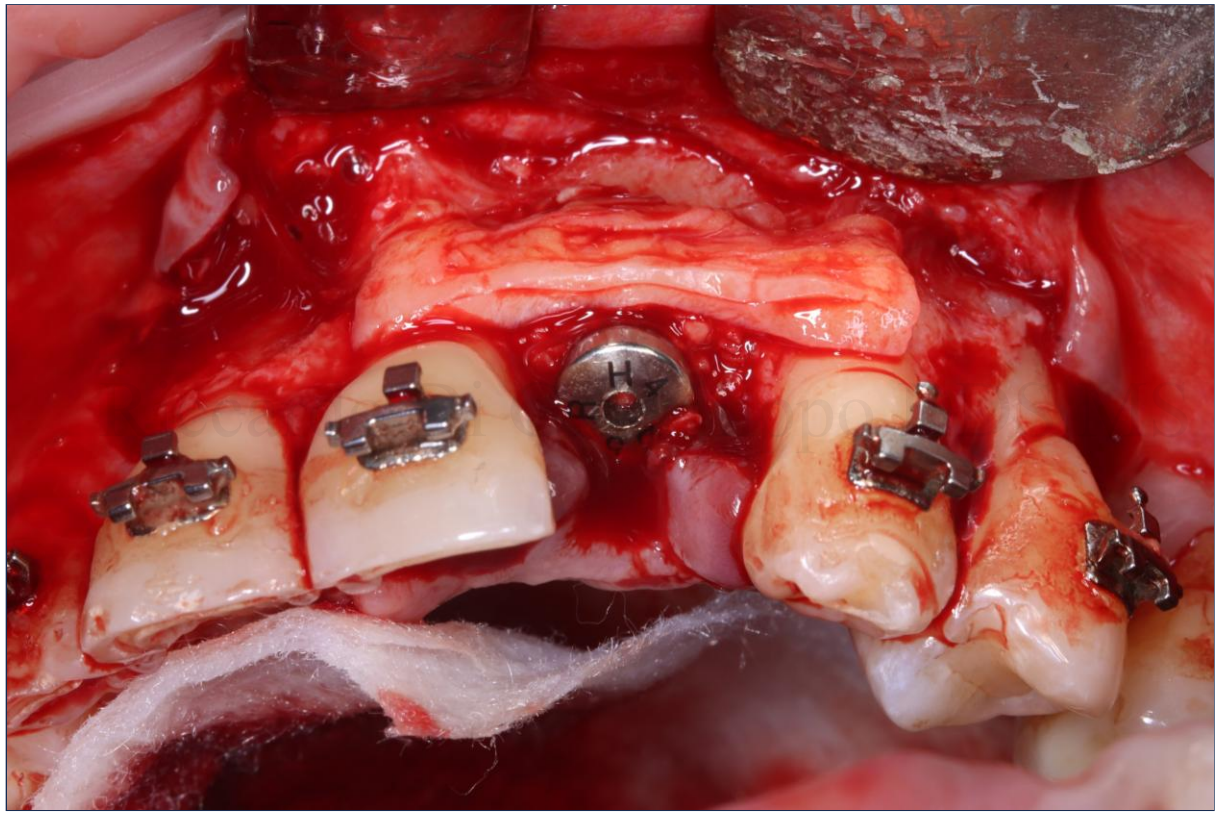


SigmaOss Allograft

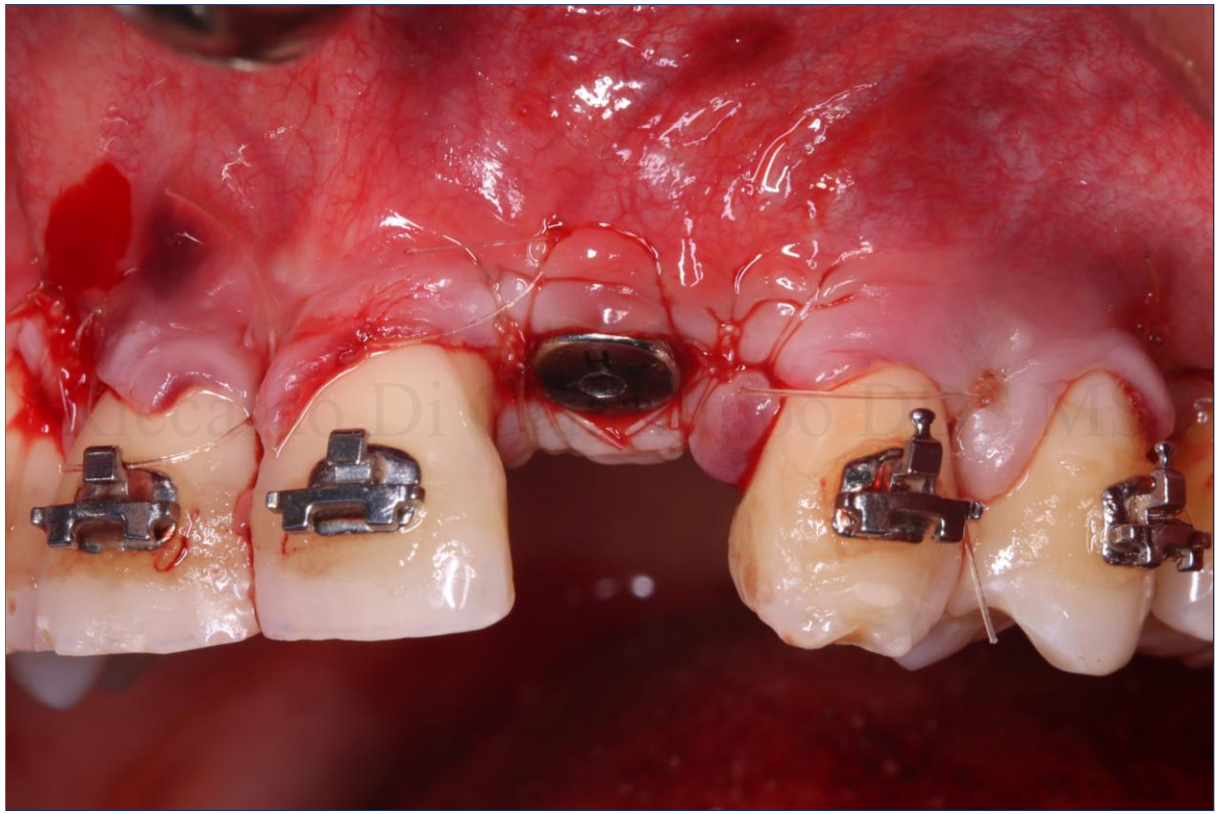


Connective tissue grafting

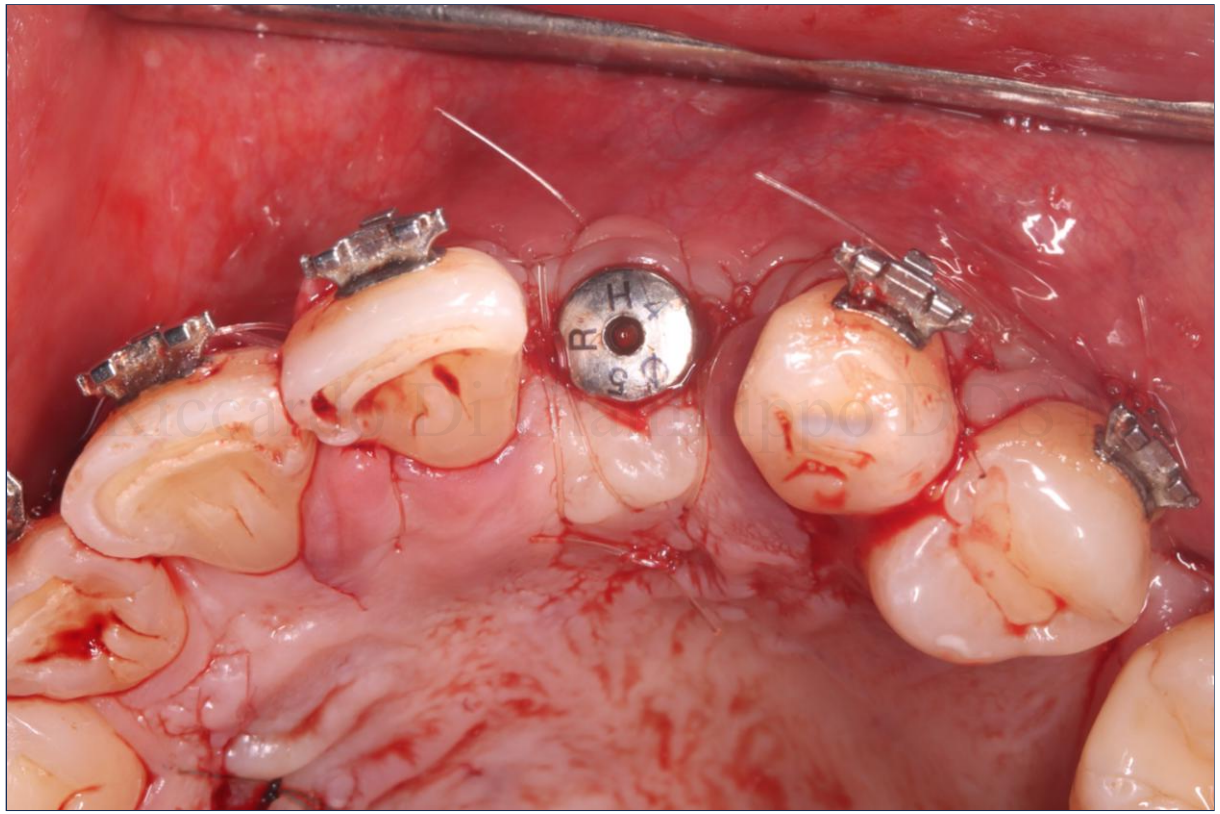




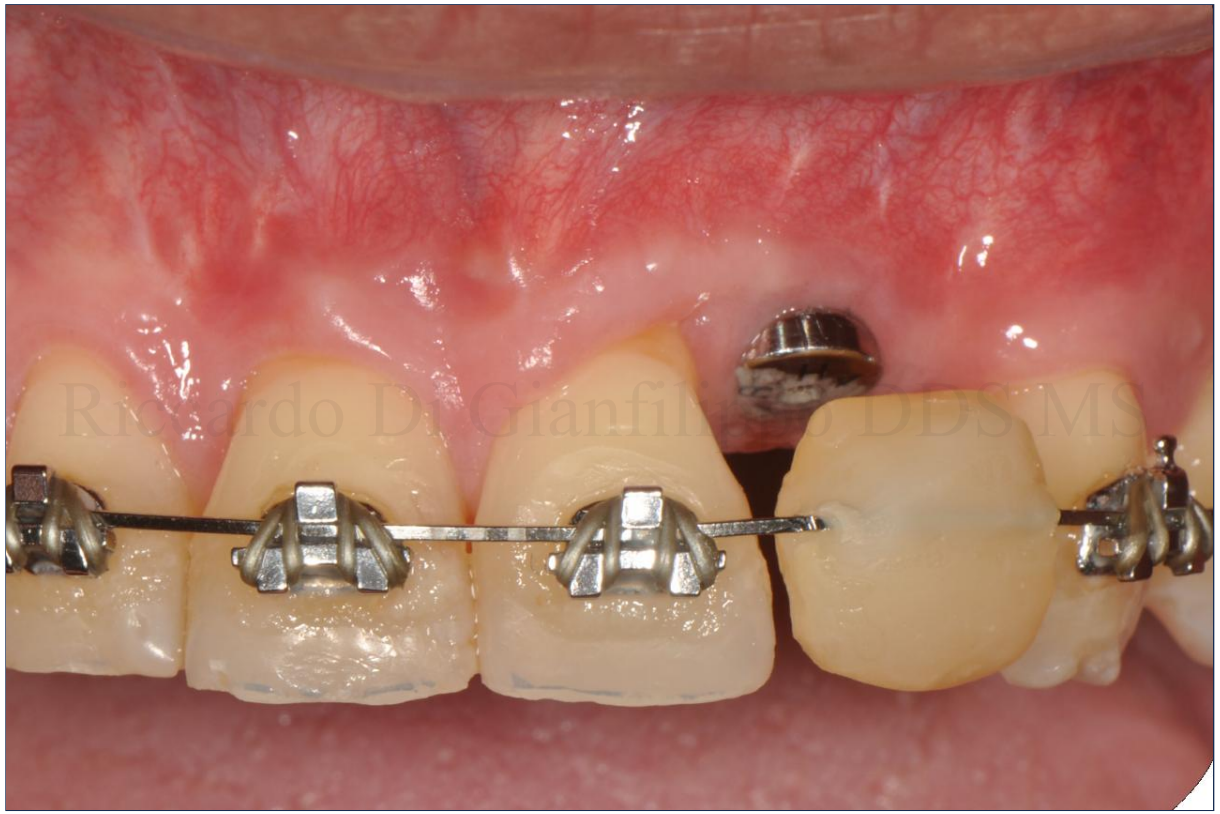
Suturing

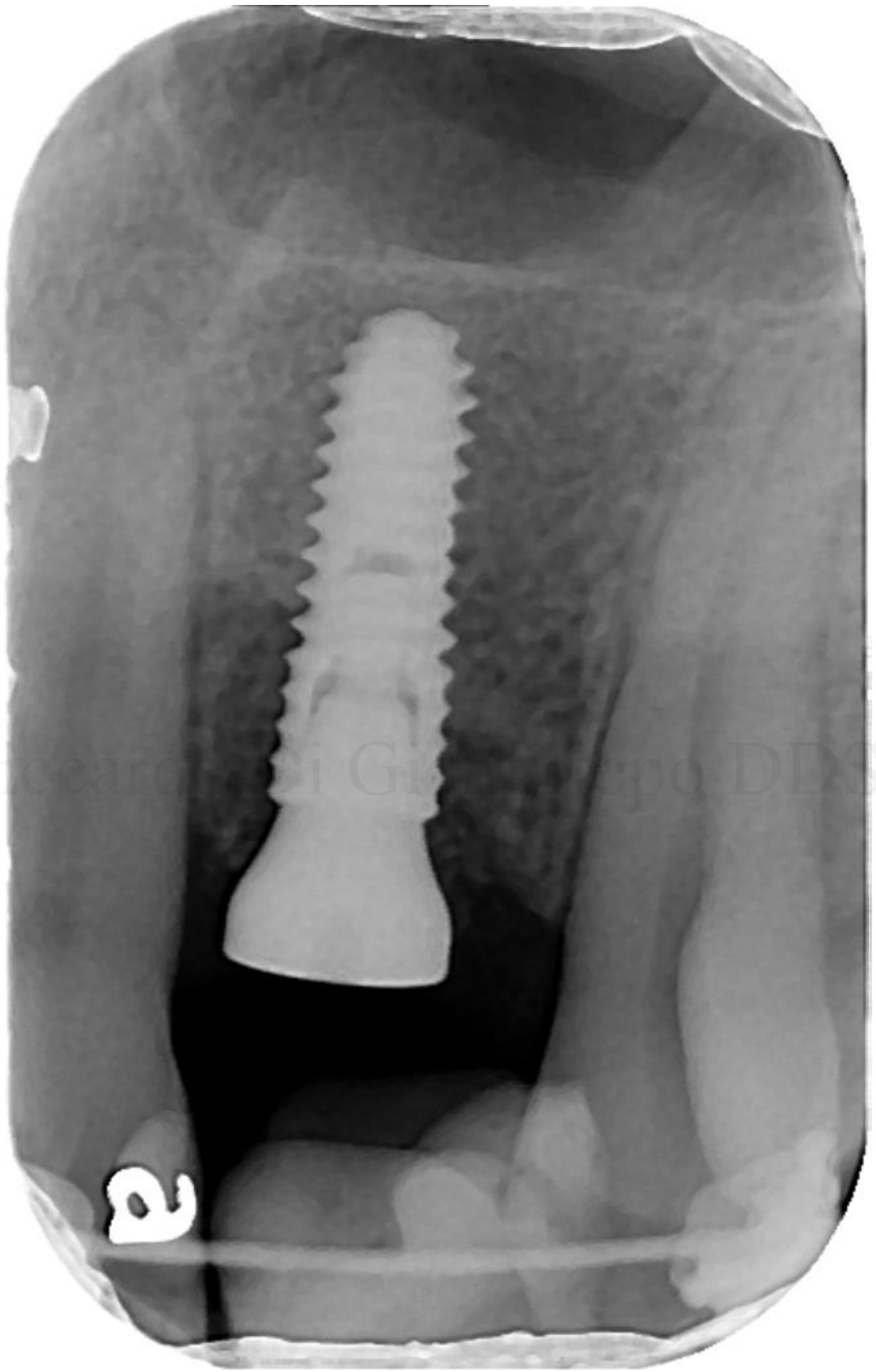


Caprosyn 6-0



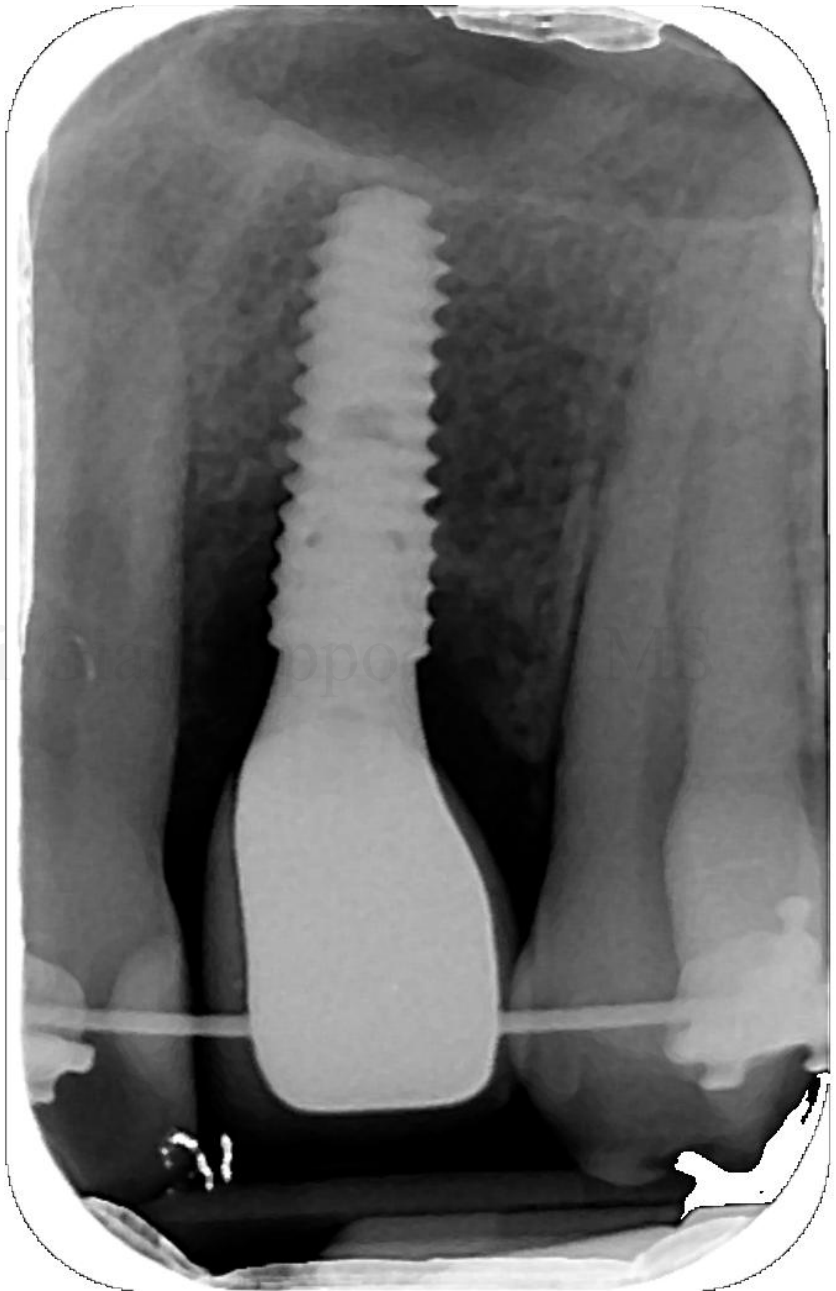
Follow-up: 3 months



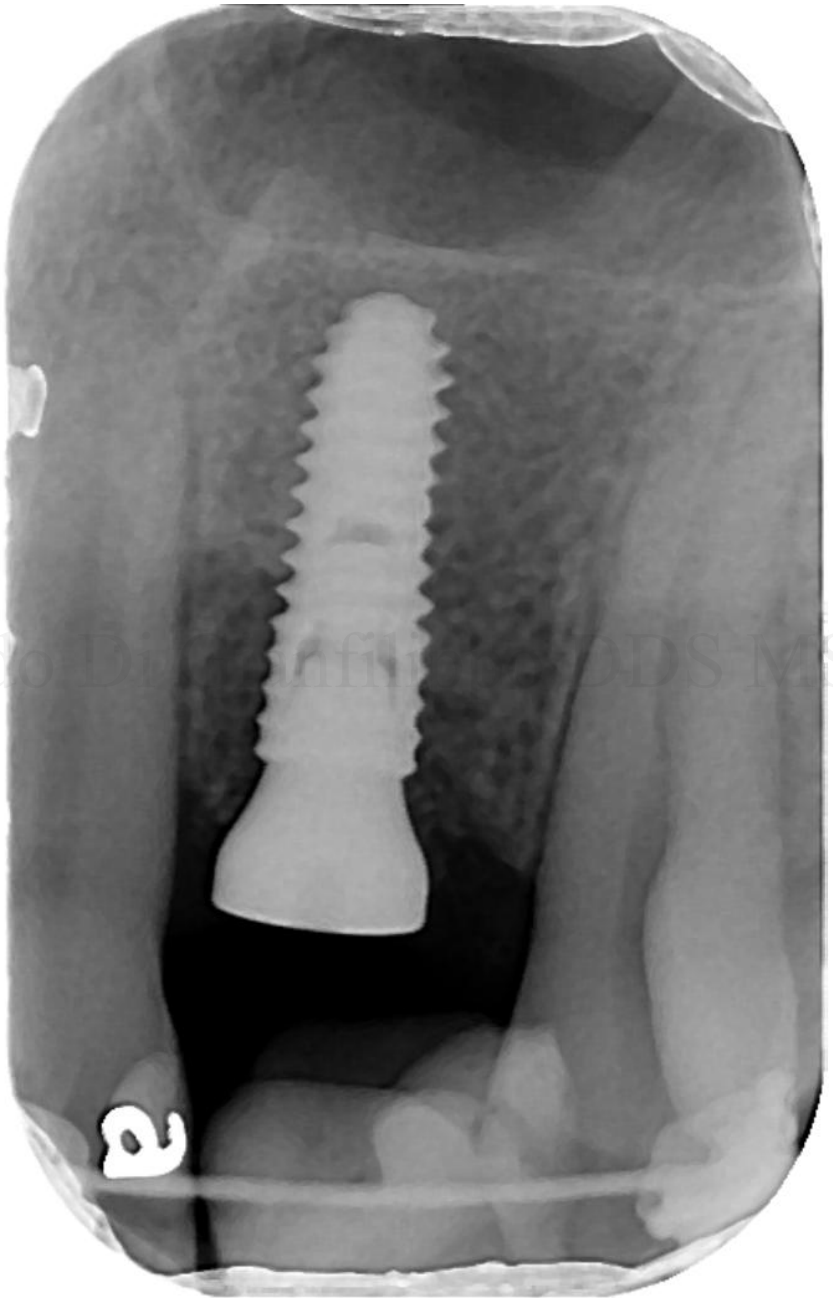


Comparison

Baseline



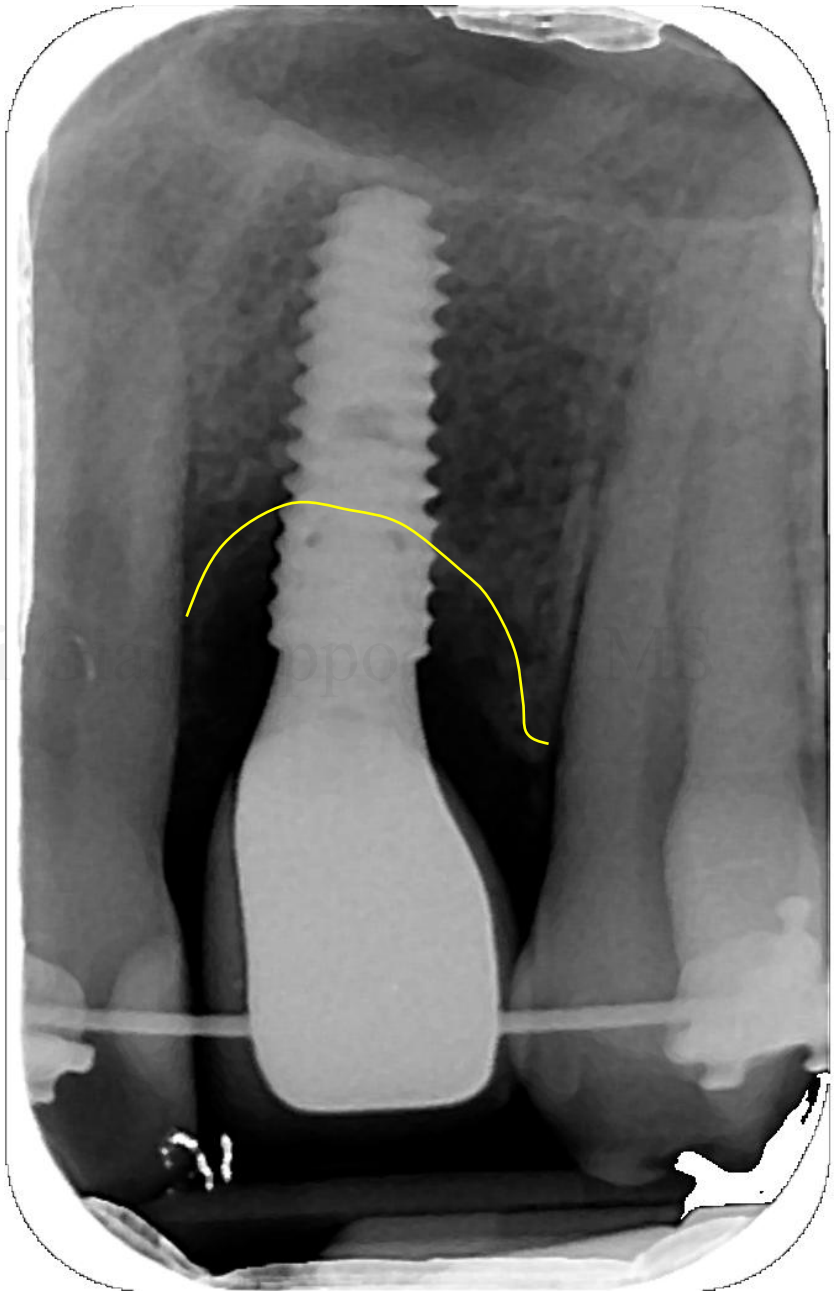
3 months



Riccardo Di Nardo Stoppoloni DDS MS Riccardo Di Nardo Stoppoloni DDS MS

Comparison

Baseline



3 months

